

THESIS SUMMARY

Optimising TNM Staging of Patients with Prostate Cancer Using WB-MRI

Vassiliki Pasoglou, Nicolas Michoux, Bertrand Tombal and Frédéric Lecouvet

Multiparametric Magnetic Resonance Imaging (mp-MRI) is the current standard of reference for the local staging of prostate cancer (PCa). On the other hand, despite the low sensitivity and specificity of Technetium Bone Scanning (BS) for the detection of bone metastases (BM) and of Body Computed Tomography CT for the detection of lymph node metastases (LNM), these techniques are routinely used, in the current clinical practice. Nevertheless, whole Body MRI (WB-MRI) and Positron Emission Tomography Computed Tomography (PET-CT) are emerging as robust tools for the staging of oncologic patients, including those with (PCa).

The available techniques (BS, WB-MRI, PET, CT) for the detection of BM in oncologic patients were compared and showed striking center differences in terms of anatomic sequences and planes used. This heterogeneity and the long acquisition time of WB-MRI protocols – due to the addition of multiple anatomic sequences in different planes – questioned whether a single three dimensional (3D) sequence could replace the multiple anatomic sequences used for node and bone staging of PCa. We demonstrated that WB-MRI is a credible tool for the detection of bone and node metastasis.

The second question addressed the possibility to obtain a complete TNM staging of PCa in a single MRI session. A WB-MRI protocol was developed to enable complete, T (local), N (regional) and M (distant) staging of PCa in a single session, in less than an hour. This ‘all-in-one’ protocol proved to be as efficient as the sum of exams currently in use for the staging of PCa (ie: mp-MRI of the prostate for ‘T’ staging, Thoraco-abdominal CT for ‘N’ staging and bone scintigraphy for ‘M’ staging).

Keywords: Prostate Cancer; Whole Body MRI; Diffusion Weighted Imaging; TNM Staging; Three Dimensional; Bone Metastasis; Node Metastasis

Prostate Cancer

Prostate cancer (PCa) is the most common non-skin cancer in America [1]. According to the American Cancer Society, PCa will affect one in five American men. In the United States more than two million men are living with PCa. Asian countries, especially China, have the lowest rates, while the USA, Scandinavia and Western Europe have the highest [2]. In addition, the relative incidence of PCa in African American men is higher than in Caucasians (1.6 times higher in the USA).

Men with first-degree relatives with PCa have an increased risk for developing the disease [3]. Furthermore, an X-linked or recessive model of inheritance has been suggested due to the excess risk of PCa in men with affected brothers compared to those with affected fathers [4].

The majority of men with PCa will remain asymptomatic. The symptoms – if they appear – are caused by the local extension of the disease and include dysuria, haematuria and erectile dysfunction. Sometimes the disease is detected only after a complication has occurred due to the metastatic spread, such as pathological fracture.

Two tests are currently widely used for the screening of PCa: the digital rectal examination (DRE) and the blood Prostate Specific Antigen (PSA) levels testing. The increase of PSA levels can be associated with benign conditions, such as prostatitis and prostate hyperplasia. The risk of PCa for PSA values <0.5 ng/ml is 6.6% and it increases to 26.9% for PSA values between 3.1 and 4.0 ng/ml [5] (**Figure 1**). It has been demonstrated that PSA-based screening reduces the rate of PCa-related deaths by 20%, even though it is associated with a high rate of over-diagnosis [6].

When the clinician suspects the presence of PCa after a DRE, a transrectal ultrasound (TRUS) with biopsies should be performed.

The most frequent sites of metastasis in patients with PCa are lymph nodes, bone, lung and liver. Bubendorf et al., carried out 19,316 autopsies in men older than 40 years old and PCa was found in 8.2% of them [7]. Lymphatic or haematogenous metastases were observed in 39.7% of all patients, and in 65.8% of patients with clinically known cancer. From the patients with distant metastasis, 90.1% of patients had bone involvement, 45.7% had lung and 25% liver metastasis (**Figure 2**).

The most widely used staging system for PCa is the Tumor Node Metastasis (TNM) system. For PCa, T1 refers

PSA level, ng/ml	Risk of PCa, %
0–0.5	6.6
0.6–1	10.1
1.1–2	17.0
2.1–3	23.9
3.1–4	26.9

Figure 1: Risk of PCa in patients with low PSA levels according to Thompson et al. [5].

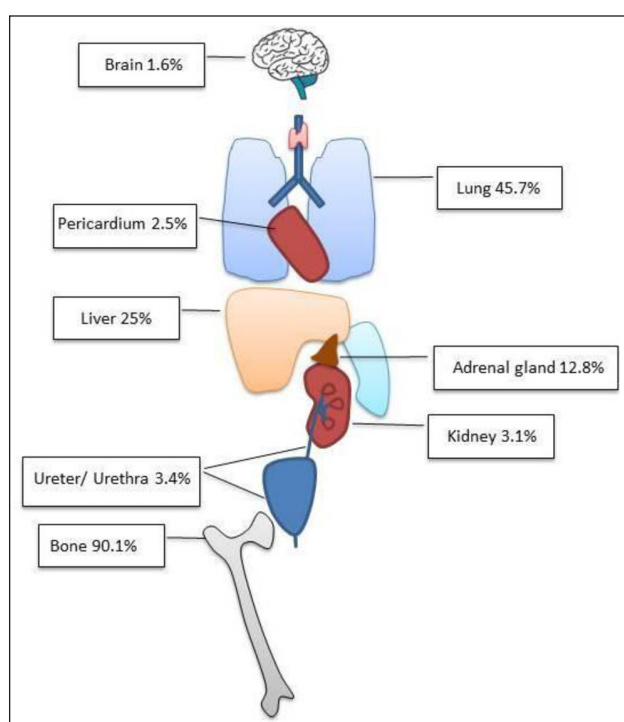

Figure 2: Distribution of haematogenous metastasis according to Bubendorf et al. (n = 556 patients) [7].

to organ-confined tumors that are clinically and radiologically occult. T2 refers to organ-confined tumors that are clinically or radiologically apparent. T3 refers to tumors that extend outside the prostatic capsule in the form of extracapsular extension or seminal vesicle invasion. T4 refers to tumors that invade the adjacent structures. Lastly, N1 indicates the presence of locoregional LNM and M1 indicates the presence of distant metastases.

For the T staging of PCa, mp-MRI is a very effective diagnostic tool and considered the gold standard [8].

For the N staging, most of the teams use a thoraco-abdominal CT, rarely MRI. The most widely used CT and MRI criteria to determine whether a node is benign or malignant are the size, the shape, the contour and the number of lymph nodes, though their diagnostic values are debatable. For instance, according to McLoud et al., the smaller the nodal diameter criterion used to separate malignant from benign nodes, the higher the sensitivity and the lower the specificity are [9]. It has been

demonstrated, however, that 10–20% of normal-sized locoregional nodes will contain tumor deposits and 30% of enlarged lymph node are benign [9, 10, 11]. A meta-analysis by Hövels et al., reported that both CT and MRI perform equally poorly in the detection of LNM from PCa [12]. Normal structures and other pathologic processes can mimic nodal disease. Common pitfalls include small bowel loops in close proximity to the retroperitoneum, normal ovaries, aberrant vessels (especially on non-contrast-enhanced CT), and normal anatomic variants such as a left-sided inferior vena (IVC) cava or duplicated IVC. Finally peritoneal nodules can mimic mesenteric or pelvic LNs and lymphoceles.

As the most common distant metastatic site of PCa is the skeleton which represents the initial metastatic site in more than 80% of PCa patients, most centers usually use bone scintigraphy with targeted X-rays when necessary for the M staging of the patients. The radionuclide used is Tc 99m bound to a bisphosphonate. BS has played a crucial role in tumor staging for years, but its reliability has been repeatedly questioned, mainly because of its lack of sensitivity and specificity [13, 14]. Due to the high incidence of false positive results (osteoarthritis, Paget's disease, fractures, etc.), a positive BS will – most of the times – lead to another modality (X-Ray, CT, MRI), in order to clarify the diagnosis, which leads to additional costs, waiting times and irradiation of the patient.

MRI plays a crucial role in the detection, characterization and follow-up of BMs. It possesses the unique advantage of directly exploring the bone marrow and as a result allows early detection of bone involvement. Numerous studies have demonstrated that MRI of the axial skeleton and, later, WB-MRI are superior to the current multistep BS +/- targeted X-rays staging protocol [15–20].

The usual WB-MRI protocols include:

- T1-weighted spin echo sequences for an optimal study of the bone marrow
- Fat suppression techniques for their sensitivity concerning the detection of bone lesions
- Diffusion Weighted Imaging (DWI). The complex process of water molecule diffusion is the basis of DWI. The unrestricted motion of water molecules is called 'free diffusion'. In biologic tissues, the movement of water is restricted, as its motion is limited by interaction with cell membranes and macromolecules. The tissue cellularity is correlated to the degree of restriction to water diffusion. In tissues with high cellularity (such as tumors), the movement of water molecules is impeded. In contrast, in regions with low cellularity or where the membranes are damaged, the motion of the water molecules is less restricted.

The use of DWI provides functional information and enables an "at-a-glance" assessment; this reduces interpretation times of examination by driving the attention of the radiologist to abnormalities, which can then be evaluated on anatomic [T1 or Short Tau inversion recovery (STIR)] whole-body MR images [21]. Whole-body DWI is used as a supplement to anatomic whole-body MR imaging, leading to im-

proved reader performance. Most importantly it enables concomitant bone and node staging (**Figure 3**) and thus it allows a global assessment of the cancer spread (N and M) in one step.

Whole body MRI

The first studies utilizing WB-MRI were published between 1997 and 2001 [22, 23, 24]. WB-MRI is increasingly used for an ample variety of applications. MRI is a highly sensitive method for early detection of BM as it allows the identification of malignant cells in the bone marrow before bone remodelling [25, 26, 27]. It represents a convenient

and cost-effective method for screening patients with malignancies [26]. Eustace et al., compared whole body STIR with Tc 99m BS in 49 patients with suspected skeletal metastases and demonstrated that WB-MRI has a better sensitivity than Tc 99m BS [28].

The main disadvantages of WB-MRI are its relatively long scanning times, motion artefacts (requiring patient cooperation or general anaesthesia) and limited specificity. However, advances in hardware and imaging techniques, including additional sequences, are reducing the impact of some of these challenges. Most importantly, the introduction of DWI radically improves the diagnostic effectiveness of WB-MRI and promotes the technique as a tool of choice for PCa staging.

Limitations of current staging methods

Accurate distant and local staging of PCa patients is crucial in order to adapt treatment to the actual stage of the disease. Patients with bone metastasis cannot receive local treatment (surgery or radiation therapy), hence accurate detection of bone disease is essential. The development of clinical trials evaluating novel compounds and local treatment in the so-called oligo-metastatic patients has rendered the accurate evaluation of the metastatic burden indispensable [29, 30, 31].

For N and M staging CT and/or abdominal MRI and Tc 99m BS with targeted X-rays (if necessary) are the most widely proposed staging methods [32, 33, 34].

Additionally to its poor sensitivity and specificity, discussed above, the aforementioned multimodality algorithm necessitates multiple hospital visits and appointments in different departments (radiology and nuclear medicine), leading to additional times and discomfort for this group of patients (who are mostly elderly with multiple comorbidities). The delays for the interpretation of all these examinations also have to be considered.

Multimodality algorithms would advantageously be replaced by one step modalities (WB-MRI and PET) protocols which have suggested their superiority and allow the rapid assessment of total tumor and all organ evaluation [35].

Concerning PET-CT, the most commonly used and widely available radiotracer is ^{18}F -FDG that is a non-specific tumor-seeking radiopharmaceutical. The use of ^{18}F -FDG is based on the heightened glycolysis in tumor cells, which provokes a high uptake of ^{18}F -FDG by the tumor. Unfortunately PCa cells have low glycolysis levels and as a result they are not ^{18}F -FDG-avid. This fact renders FDG PET modality poorly efficient for the detection of PCa metastasis [36]. Furthermore, kidneys secrete ^{18}F -FDG and as a result there is a physiological uptake by the urinary tract. This explains a suboptimal analysis of the urinary tract in general. Recently, promising Choline and Prostate-specific membrane antigen (PSMA) tracers have been developed for nuclear medicine techniques. PSMA is a cell surface protein overexpressed by PCa cells. Ligands of PSMA are labelled with ^{68}Ga , Tc 99m and $^{123/124/131}\text{I}$ for the detection of PCa metastases or local relapse [37, 38, 39]. Afshar-Oromieh et al. demonstrated that suspicious PCa lesions present excellent contrast as early as 1 h post-injection of

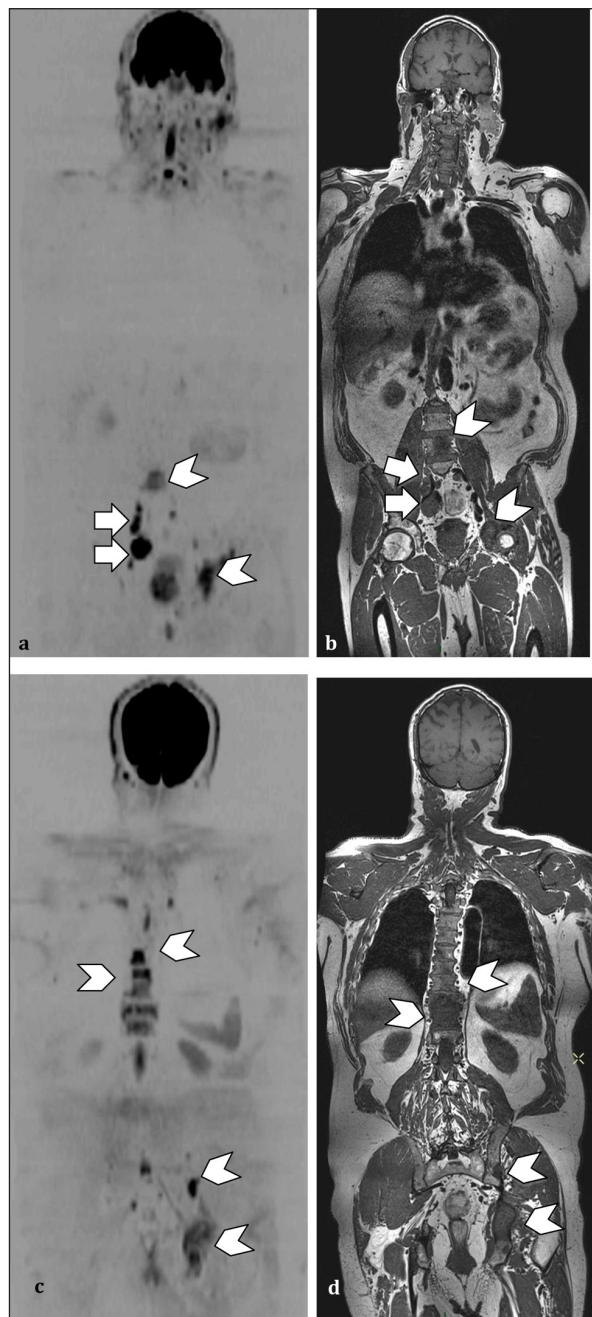

Figure 3: (a and c) Whole body DWI (b and d) Anatomic T1 sequence. PCa patient with nodes (arrows) and bone metastasis (arrowheads) detected by DWI and confirmed by the anatomic sequences.

PSMA [40]. In a retrospective analysis of 319 patients who underwent Ga-PSMA-ligand PET-CT, the same team found that PSMA is highly specific for PCa and detects the disease in a high percentage of patients (82.8%) [41].

All of the methods mentioned above are irradiating and require the injection of contrast material or radioactive tracers.

Regarding WB-MRI, even though various studies demonstrated its superiority compared to the current staging methods, there is an important heterogeneity between different countries, centers, or even teams, regarding the anatomic sequences, acquisition planes and duration of the examination [42]. Thus, there is an urgent need for precision and standardization of the protocols, depending on the cancer type and the patient.

Value of imaging in the detection of bone metastasis

We effectuated a large-scale review in order to determine the value of the different techniques for the detection of bone metastasis. We quickly observed an important heterogeneity regarding the MRI protocols used by different teams concerning WB-MRI. Our results confirmed that the recommendations for bone staging differ depending on the primary cancer.

WB-MRI was superior to BS for BM detection, independently of the primary cancer.

The addition of DWI to WB-MRI protocols significantly improves the sensitivity but the need of anatomic sequences is indisputable.

The diagnostic accuracy of WB-MRI and PET-CT appeared roughly equivalent but WB-MRI is superior in lesion-based analysis when PET-CT does better than WB-MRI in patient-based analysis, especially in breast and neuroendocrine tumors.

It has to be highlighted that an advantage of MR imaging is the lack of radiation exposure, contrast injection and its sensitivity to bone marrow infiltration regardless of the primary cancer, as PET-CT relies on the affinity of the cancer for a given tracer.

We observed a lack of studies comparing WB-MRI to PET-CT with new radiotracers, such as ^{18}NaF , ^{11}C and ^{18}F Choline and labelled PSMA.

In general, cancer staging cannot be based on one technique, but it will most likely be shared between WB-MRI and PET according to the primary cancer.

3D T1-weighted MRI protocol for prostate cancer staging

Anatomic and functional DWI sequence must be acquired for the N and M staging of oncologic patients. According to our review, there is an important heterogeneity concerning the sequences and the anatomic planes that are used. The heterogeneity between teams concerns the 'anatomic part' of the protocol. A need for harmonisation arises, in order to standardize the WB-MRI protocols. This wide variability of sequences and planes led us to the development of a three dimensional (3D) WB-MRI sequence which can be reconstructed in any plane and could potentially stand alone as the anatomic counterpart of a WB-MRI protocol (Figure 4). We tried to simplify the WB-MRI protocol by

developing a fast and reliable 3D anatomic MRI sequence for all organ (N+M) screening. We compared this new sequence with the MRI protocol routinely used in our center, which consists of a two dimensional (2D) coronal T1 WB-MRI and a sagittal proton density fat suppression sequence of the whole spine (PDFS), for concurrent bone and node staging.

The new sequence we developed is a 3D turbo spin-echo SPACE (sampling perfection with application optimized contrast using different flip angle evolutions) pulse sequence in coronal plane that was implemented to get high spatial resolution and high contrast resolution in T1, while limiting both the specific absorption rate and the acquisition time. An elliptic k-space filter was applied. Then, in-plane spatial resolution was chosen so as to be the closest to that of the 2D pulse sequence and to be 'as isotropic as possible'. The acquisition time is 18.5 minutes.

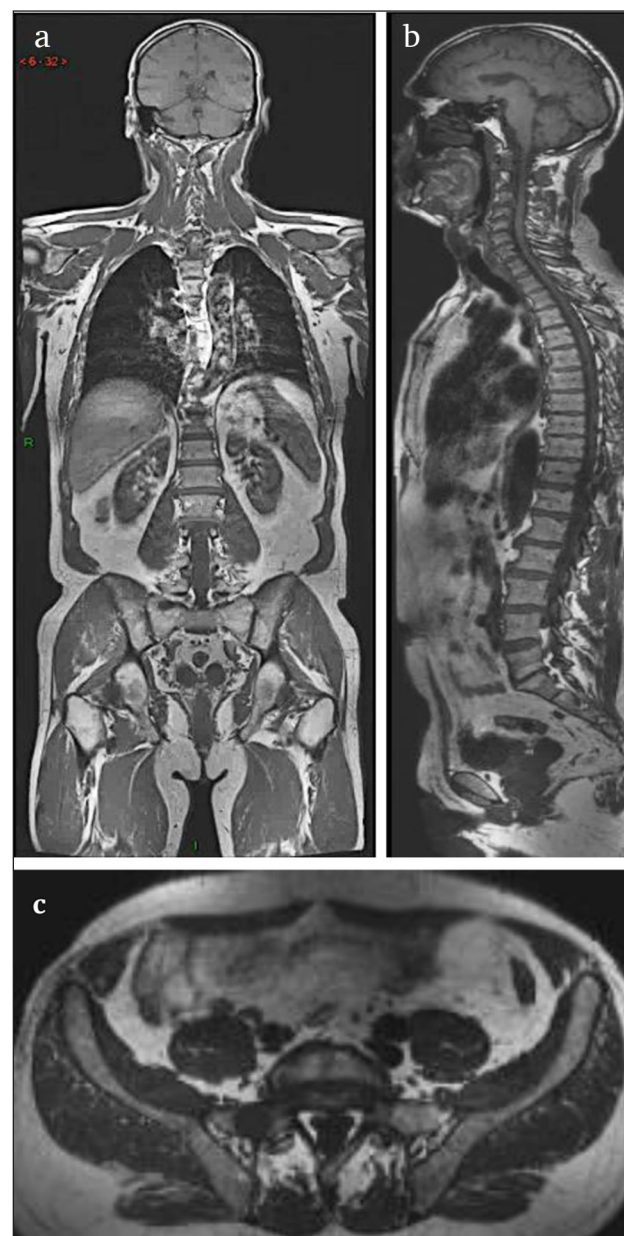

Figure 4: 3D T1 anatomic MRI sequence reconstructed in coronal (a), sagittal (b) and axial plane (c).

Technical note

The long acquisition and post-processing times until recently limited the use of 3D sequences; however, the development of more effective imaging techniques and high-performance MR imaging workstations have allowed overcoming these problems. The reduction of the duration of the sequence is crucial. Increasing the slices' thickness from 1 to 1.5mm can reduce the time of the acquisition but with subsequent loss in isotropy and quality of image. Another way to reduce the duration of the sequence is to increase the parallel imaging (PI) acceleration factor (we already operate in parallel imaging with an acceleration factor 3). Most modern MR systems are built in a parallel architecture, consisting of a body transmit coil and set of local receiver coils that feed into parallel channels for signal amplification and processing. In PI, information about coil positions and sensitivities can be used to reduce the number of phase-encoding steps and speed up imaging. This is quantified by the PI acceleration factor (typically between 2 and 6). The temporal and spatial resolution requirements – the field strength at which the study is performed and the object of interest – all lead to the decision to use PI acceleration.

The major advantages of PI:

- Significant reduction of image acquisition time. This is inversely related to the acceleration factor (R). If $R = 2$ then image acquisition time is cut in half.
- Reduction in susceptibility artefacts. The PI acquisi-

tion and reconstruction process lessens phase-related distortions in the MR signal. This is especially advantageous in echo-planar sequences.

Study group

Thirty consecutive patients with PCa who were considered as high risk for metastases (PSA > 20 ng/ml, Gleason ≥ 8 , or T stage $\geq 3a$) [34] were prospectively enrolled between February and December 2012. The mean patient age ($\pm$ standard deviation) was 69 ± 3.3 years. The mean prostate-specific antigen level was 31 ± 28 ng/mL. Three patients were not enrolled because of contraindications to MR imaging.

Results

The 3D sequence is superior to the 2D concerning the quality of image (signal-to-noise and contrast-to-noise ratios). On 3D T1 reading, significantly more ($p < 0.05$) patients with node metastasis are detected than on 2D T1 with or without PDFS (observer 1 : area under the curve (AUC) = 1.00 for 3DT1, 0.81 for 2DT1 + PDFS imaging, and 0.73 for 2DT1; observer 2: AUC = 1.00 for 3DT1, 0.81 2DT1+PDFS, and 0.81 for 2DT1) (**Figure 5**). No significant difference was observed between sequences for detecting patients with bone metastases ($P \geq 0.317$ for all) (**Figure 6**). Concerning the number of metastatic lesions detected by the observers, whole-body 3DT1 had a significantly higher sensitivity ($p < 0.05$) than 2DT1 and 2DT1+PDFS for detecting adenopathies (observer 1: sensitivity = 100% for 3DT1, 44% for 2DT1+PDFS

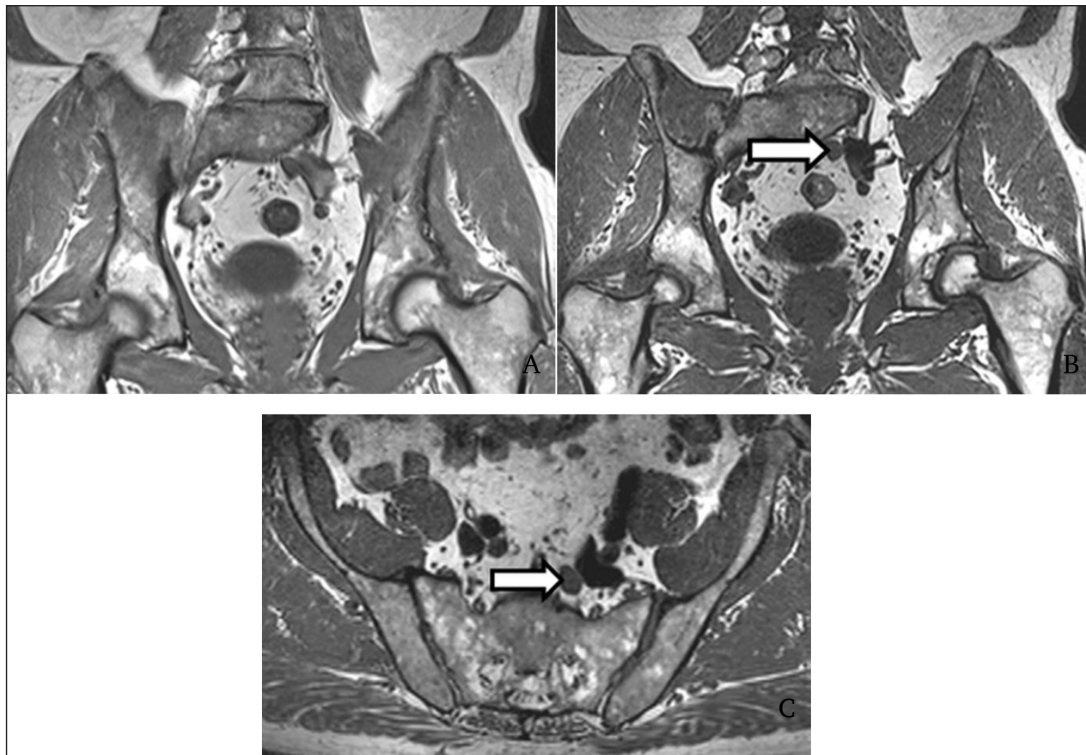

Figure 5: Detection of a node in a 57-year-old PCa patient. The enlarged LN was missed by both readers on 2DT1 sequence (**A**) but correctly identified by both on 3D T1 sequence (**B**). Axial reconstruction obtained with multiplanar reformation at same level confirms the presence of an enlarged LN (**C**).

Reprinted from 'Whole-body 3D T1-weighted MR imaging in patients with prostate cancer: feasibility and evaluation in screening for metastatic disease' Pasoglou V., Michoux N., Peeters F., Larbi A., Tombal B., Omoumi P., Vande Berg B., Lecouvet F.E, *Radiology*. 2015 Apr; 275(1): 155–66. [43] With the permission of RSNA.

, and 33% for 2DT1; observer 2: sensitivity = 92% for 3DT 1, 39% for 2DT1+PDFS, and 39% for 2DT 1), while whole-body 2DT1 had a significantly lower sensitivity ($p < 0.05$) than 3DT1 and 2DT1+PDFS for detecting bone metastasis (observer 1: sensitivity = 98% for 3DT1, 83% for 2DT1+PDFS, and 63% for 2DT1; observer 2: sensitivity = 100% for 3DT1, 85% for 2DT1+PDFS, and 68% for 2DT1).

Inter-observer agreement with the 3DT1 sequence was higher than that with 2DT1 for the detection of node metastasis on a per-patient and a per-lesion basis. Only limited discrepancies were noted between observers with 3DT1 in the detection of LNs, which may be difficult on 2DT1. The agreement was also very good for detecting BM.

The sagittal plane can potentially replace the additional spine sequences and the axial plane can be used for the detection of adenopathies and the study of 'difficult' regions as the posterior elements of the spine and the rib cage.

MRI protocol for comprehensive prostate cancer staging

After demonstrating that our 3D T1 anatomic sequence is superior to the combination of 2D sequences for the detection of prostate cancer metastasis we used it to build

a new WB-MRI protocol for the simultaneous T, N, and M staging of PCa (**Figure 7**).

It has been demonstrated that in most PCa patients, the usual sites of metastases are the pelvic LNs and/or the hematopoietic red marrow of the axial skeleton [44, 45, 46]. Visceral metastases are rare and usually appear in later stages of the disease [45].

Our goal was to assess the feasibility and value of an 'all-in-one' TNM staging protocol combining mp-MRI of the prostate for the local (T staging) with a WB-MRI protocol for the detection of node (N staging) and bone metastasis (M staging) (**Figure 8**). This new protocol could potentially replace the multiparametric protocol used until today: a mp-MRI for the local staging, a BS +/- targeted X-rays for the M staging and a Thoraco-abdominal CT for the N staging (**Figure 9**).

When we compare WB-MRI and routine work-up (combination of BS±TXR and CT) for assessing global metastatic status (N and M Staging) of a PCa patient, WB-MRI is significantly superior for the detection of bone and node metastasis of PCa. For the detection of bone or node metastasis, sensitivities of BS±TXR combined with CT and of WB-MRI were 85% and 100%, respectively, and specificities were 88% and 100%, respectively.

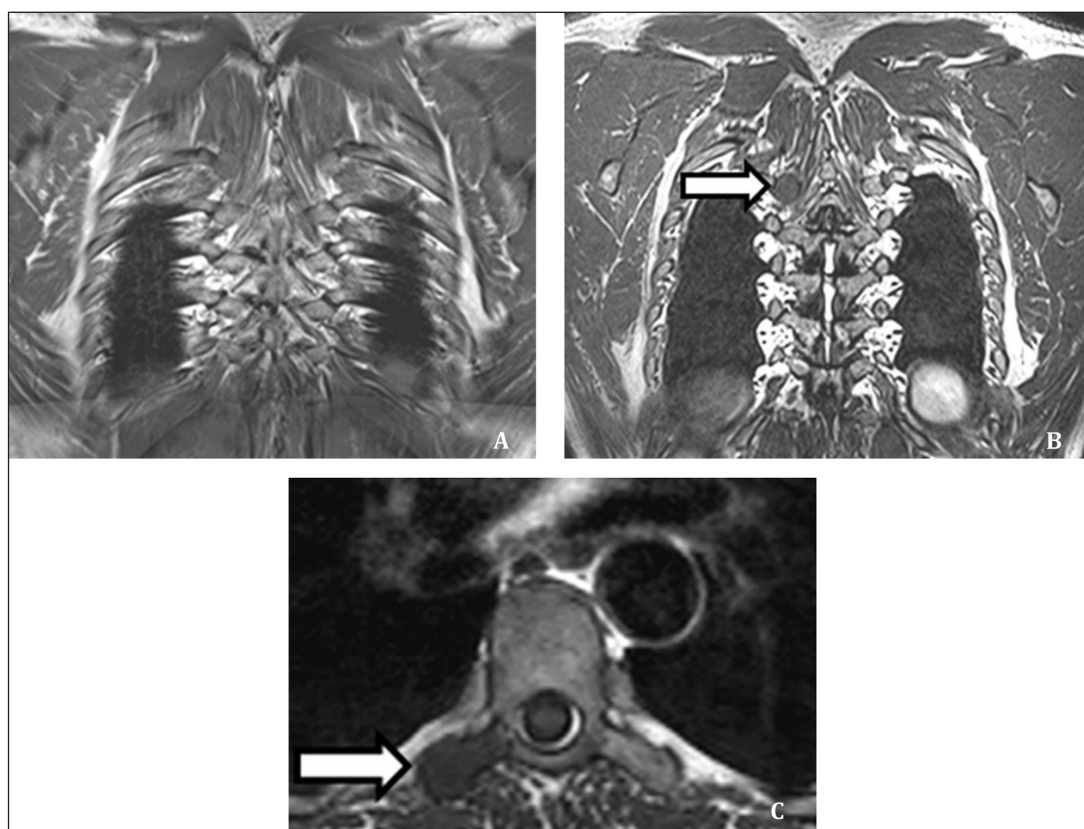

Figure 6: Detection of a BM in a 63 year old PCa patient. The lesion was missed by both readers on 2DT1 sequence (**A**) but correctly identified by both on 3D T1 sequence (**B**). Axial reconstruction obtained with multiplanar reformation at same level confirms the presence of a BM (**C**).

Reprinted from 'Whole-body 3D T1-weighted MR imaging in patients with prostate cancer: feasibility and evaluation in screening for metastatic disease' Pasoglou V., Michoux N., Peeters F., Larbi A., Tombal B. Omoumi P., Vande Berg B., Lecouvet F.E, *Radiology*. 2015 Apr; 275(1): 155–66. [43] With the permission of RSNA.

ALL IN ONE MRI Pca STAGING report sheet														
<u>PATIENT NAME:</u>	<u>DOB :</u>	<u>ID :</u>												
LOCAL STATUS (T STAGING)  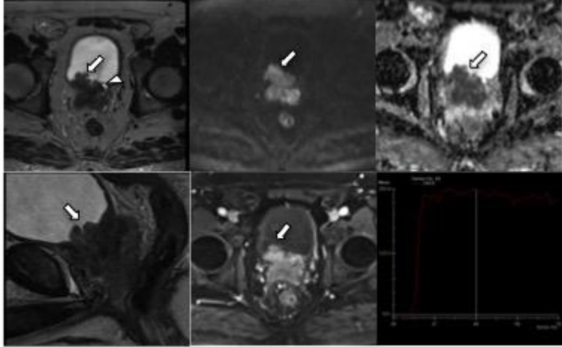 <table border="1" style="width: 100%; border-collapse: collapse;"> <thead> <tr> <th style="background-color: black; color: white;"></th> <th style="background-color: black; color: white;">ESUR Score</th> </tr> </thead> <tbody> <tr> <td>Extra capsular</td> <td>5</td> </tr> <tr> <td>Seminal vesicles</td> <td>4</td> </tr> <tr> <td>Distal sphincter</td> <td>4</td> </tr> <tr> <td>Bladder neck</td> <td>4</td> </tr> <tr> <td>Other organ</td> <td>rectum</td> </tr> </tbody> </table> <u>Multiparametric MRI of the prostate : summary.</u> Cancer location: Diffuse infiltration of the prostate Extracapsular spread: 17				ESUR Score	Extra capsular	5	Seminal vesicles	4	Distal sphincter	4	Bladder neck	4	Other organ	rectum
	ESUR Score													
Extra capsular	5													
Seminal vesicles	4													
Distal sphincter	4													
Bladder neck	4													
Other organ	rectum													
GENERAL STATUS (N AND M STAGING)  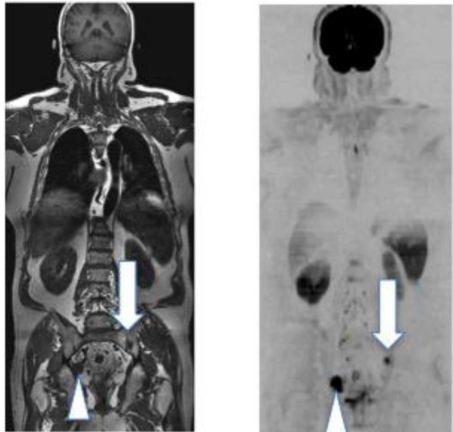 <table border="1" style="width: 100%; border-collapse: collapse;"> <thead> <tr> <th style="background-color: black; color: white;"></th> <th style="background-color: black; color: white;">0/1</th> </tr> </thead> <tbody> <tr> <td>Bone mets</td> <td>1</td> </tr> <tr> <td>Node mets</td> <td>1</td> </tr> </tbody> </table> <u>Whole body MRI T1 and DWI : summary (Arrow=bone met; arrowhead=node met)</u> Nodes: Bone metastasis:				0/1	Bone mets	1	Node mets	1						
	0/1													
Bone mets	1													
Node mets	1													
CONCLUSION: T4 N1 M1														

Figure 7: An example of an ‘all-in-one’ sheet, for the clinician with the summary of local, nodal and bone status of the patient.

Conclusions

WB-MRI is superior to BS for BM detection, independently of the primary cancer and the addition of DWI improves the sensitivity. Results are less clear-cut regarding the comparison between WB-MRI and PET-CT. WB-MRI appears to be superior in lesion-based analysis when PET-CT exceeds WB-MRI in patient-based analysis. Undeniably, current cancer staging cannot be based on one sole technique but it will most likely be shared between WB-MRI and PET according

to the primary cancer. In PCa, in patient-based analysis, WB-MRI+DWI is more accurate than FDG PET-CT and BS.

We constructed a 3D T1 whole body sequence for the bone and node staging of high-risk PCa patients. We optimized the quality of image in comparison to the standard two-dimensional sequence and the duration of this new sequence was shortened/minimized down to 18 minutes. We introduced this sequence in clinical practice and compared it with current MRI anatomic protocol,

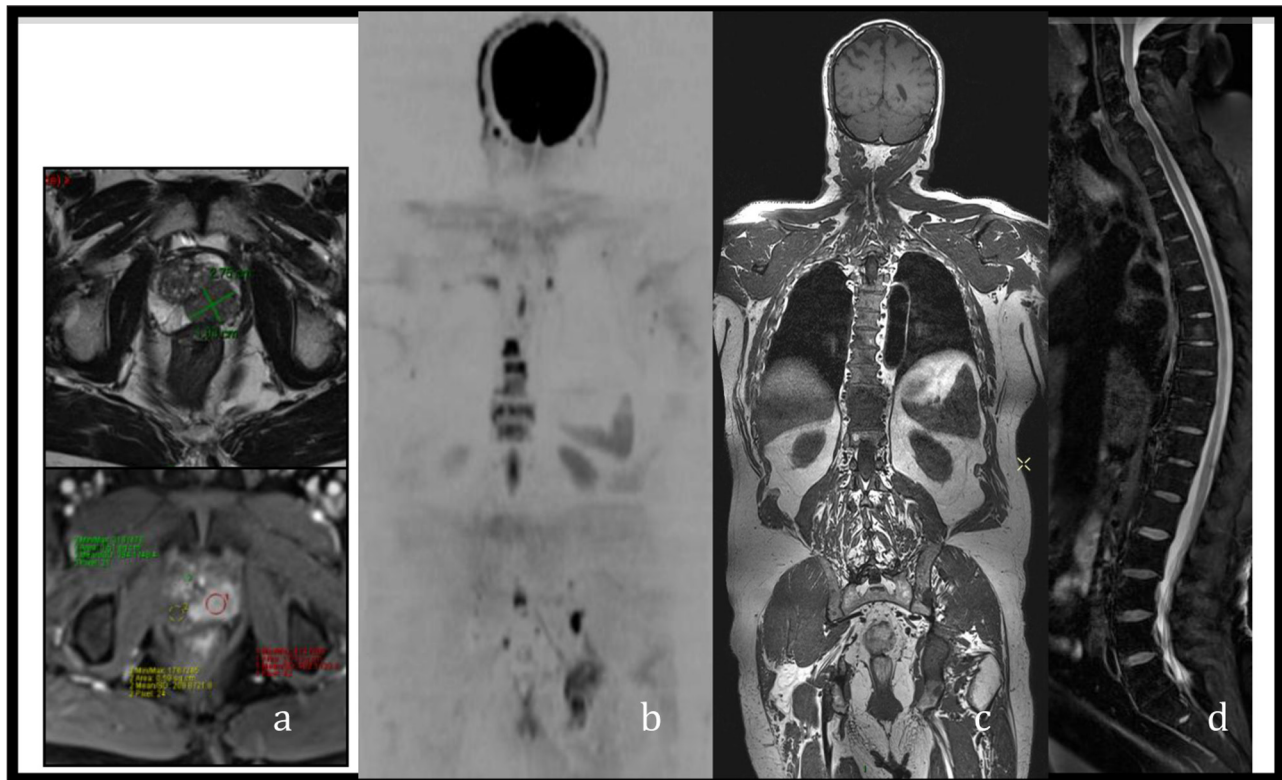

Figure 8: 'All-in-one' MRI protocol for the concurrent TNM staging of PCa (a) mp-MRI of the prostate for the T staging (b, c) and (d) 3D T1 sequence, DWI and PDFS of the spine for the N and M staging.

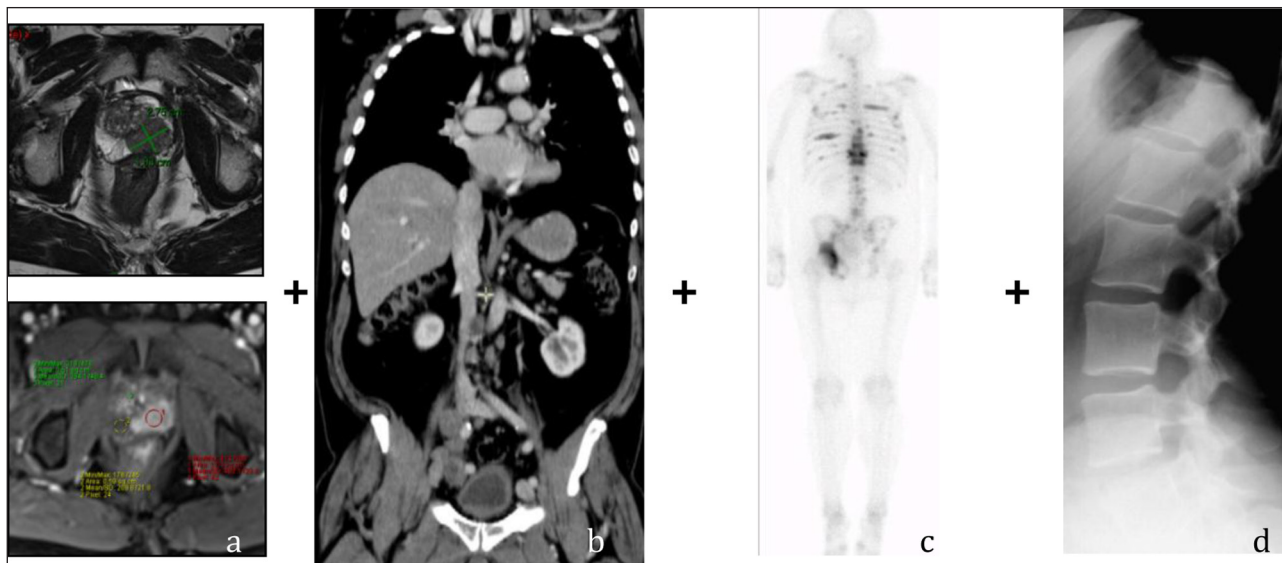

Figure 9: The multiparametric protocol (a) mp-MRI for the T staging (b) Thoraco-abdominal CT for the N staging (c) BS (d) Targeted X-Rays for the M-Staging.

which includes 2D T1 WB-MRI, with or without sagittal fat suppression sequence of the spine. Our results demonstrated that 3DT1 is feasible and provides better SNR and CNR compared with 2D sequences, with a diagnostic performance that is as good or better than the sum of 2D sequences for the detection of bone metastases and better for the detection of LNM.

Finally we developed a single step 'all-in-one' protocol for the staging of high-risk PCa patients consisting

of a WB-MRI anatomic sequence including diffusion weighted imaging (DWI) and prostate mp-MRI. This new protocol was compared to the routine bone and node workup [BS $\pm$ targeted X Rays if necessary (BS $\pm$ TXR) and contrast CT]. Our results demonstrated that TNM staging of PCa is feasible in less than one hour in an MRI session combining mp-MRI and WB-MRI, outperforming the routine screening for discriminating patients with or without metastasis.

Funding Information

This work was supported by grants from FNRS-televie and Foundation Contre le Cancer.

Competing Interests

The authors have no competing interests to declare.

References

1. **PC Foundation.** *Understanding Prostate Cancer*. 2015
2. **Gronberg, H.** Prostate cancer epidemiology. *Lancet* 2003; 361: 859–864. DOI: [http://dx.doi.org/10.1016/S0140-6736\(03\)12713-4](http://dx.doi.org/10.1016/S0140-6736(03)12713-4)
3. **Whittemore, AS, Wu, AH, Kolonel, LN,** et al. Family history and prostate cancer risk in black, white, and Asian men in the United States and Canada. *Am J Epidemiol*. 1995; 141: 732–740.
4. **Monroe, KR, Yu, MC, Kolonel, LN,** et al. Evidence of an X-linked or recessive genetic component to prostate cancer risk. *Nat Med*. 1995; 1: 827–829. DOI: <http://dx.doi.org/10.1038/nm0895-827>
5. **Thomson, V, Pialat, JB, Gay, F,** et al. Whole-body MRI for metastases screening: a preliminary study using 3D VIBE sequences with automatic subtraction between noncontrast and contrast enhanced images. *Am J Clinical Oncol*. 2008; 31: 285–292. DOI: <http://dx.doi.org/10.1097/COC.0b013e31815e3ff4>
6. **Schroder, FH, Hugosson, J, Roobol, MJ,** et al. Screening and prostate-cancer mortality in a randomized European study. *New Engl J Med*. 2009; 360: 1320–1328. DOI: <http://dx.doi.org/10.1056/NEJMoa0810084>
7. **Bubendorf, L, Schopfer, A, Wagner, U,** et al. Metastatic patterns of prostate cancer: an autopsy study of 1,589 patients. *Hum Pathol*. 2000; 31: 578–583. DOI: <http://dx.doi.org/10.1053/hp.2000.6698>
8. **Engelbrecht, MR, Jager, GJ, Laheij, RJ,** et al. Local staging of prostate cancer using magnetic resonance imaging: a meta-analysis. *Eur Radiol*. 2002; 12: 2294–2302. DOI: <http://dx.doi.org/10.1007/s00330-002-1389-z>
9. **McCloud, TC, Bourgouin, PM, Greenberg, RW,** et al. Bronchogenic carcinoma: analysis of staging in the mediastinum with CT by correlative lymph node mapping and sampling. *Radiology*. 1992; 182: 319–323. DOI: <http://dx.doi.org/10.1148/radiology.182.2.1732943>
10. **Kayser, K, Bach, S, Bulzebruck, H,** et al. Site, size, and tumour involvement of resected extrapulmonary lymph nodes in lung cancer. *J Surg Oncol*. 1990; 43: 45–49. DOI: <http://dx.doi.org/10.1002/jso.2930430112>
11. **Gross, BH, Glazer, GM, Orringer, MB,** et al. Bronchogenic carcinoma metastatic to normal-sized lymph nodes: frequency and significance. *Radiology*. 1988; 166: 71–74. DOI: <http://dx.doi.org/10.1148/radiology.166.1.3336704>
12. **Hovels, AM, Heesakkers, RA, Adang, EM,** et al. The diagnostic accuracy of CT and MRI in the staging of pelvic lymph nodes in patients with prostate cancer: a meta-analysis. *Clin Radiol*. 2008; 63: 387–395. DOI: <http://dx.doi.org/10.1016/j.crad.2007.05.022>
13. **Schirrmeister, H, Guhlmann, A, Kotzerke, J,** et al. Early detection and accurate description of extent of metastatic bone disease in breast cancer with fluoride ion and positron emission tomography. *J Clinical Oncol*. 1999; 17: 2381–2389.
14. **Jacobson, AF and Fogelman, I.** Bone scanning in clinical oncology: does it have a future? *Eur J Nucl Med*. 1998; 25: 1219–1223. DOI: <http://dx.doi.org/10.1007/s002590050287>
15. **Lecouvet, FE, El Mouedden, J, Collette, L,** et al. Can whole-body magnetic resonance imaging with diffusion-weighted imaging replace Tc 99m bone scanning and computed tomography for single-step detection of metastases in patients with high-risk prostate cancer? *Eur Urol*. 2012; 62: 68–75. DOI: <http://dx.doi.org/10.1016/j.eururo.2012.02.020>
16. **Lecouvet, FE, Simon, M, Tombal, B,** et al. Whole-body MRI (WB-MRI) versus axial skeleton MRI (AS-MRI) to detect and measure bone metastases in prostate cancer (PCa). *Eur Radiol*. 2010; 20: 2973–2982. DOI: <http://dx.doi.org/10.1007/s00330-010-1879-3>
17. **Daffner, RH, Lupetin, AR, Dash, N,** et al. MRI in the detection of malignant infiltration of bone marrow. *AJR Am J Roentgenol*. 1986; 146: 353–358. DOI: <http://dx.doi.org/10.2214/ajr.146.2.353>
18. **Engelhard, K, Hollenbach, HP, Wohlfart, K,** et al. Comparison of whole-body MRI with automatic moving table technique and bone scintigraphy for screening for bone metastases in patients with breast cancer. *Eur Radiol*. 2004; 14: 99–105. DOI: <http://dx.doi.org/10.1007/s00330-003-1968-7>
19. **Nakanishi, K, Kobayashi, M, Takahashi, S,** et al. Whole body MRI for detecting metastatic bone tumor: comparison with bone scintigrams. *Magnetic Resonance in Medical Sciences: MRMS: An official journal of Japan Society of Magnetic Resonance in Medicine*. 2005; 4: 11–17. DOI: <http://dx.doi.org/10.2463/mrms.4.11>
20. **Gosfield, E, 3rd, Alavi, A and Kneeland, B.** Comparison of radionuclide bone scans and magnetic resonance imaging in detecting spinal metastases. *J Nucle Med*. 1993; 34: 2191–2198.
21. **Lecouvet, FE, Vande Berg, BC, Malghem, J,** et al. Diffusion-weighted MR imaging: adjunct or alternative to T1-weighted MR imaging for prostate carcinoma bone metastases? *Radiology*. 2009; 252: 624. DOI: <http://dx.doi.org/10.1148/radiol.2522090263>
22. **Barkhausen, J, Quick, HH, Lauenstein, T,** et al. Whole-body MR imaging in 30 seconds with real-time true FISP and a continuously rolling table platform: feasibility study. *Radiology*. 2001; 220: 252–256. DOI: <http://dx.doi.org/10.1148/radiology.220.1.r01jn07252>

23. **Daldrup-Link, HE, Franzius, C, Link, TM**, et al. Whole-body MR imaging for detection of bone metastases in children and young adults: comparison with skeletal scintigraphy and FDG PET. *AJR Am J Roentgenol*. 2001; 177: 229–236. DOI: <http://dx.doi.org/10.2214/ajr.177.1.1770229>
24. **Steinborn, MM, Heuck, AF, Tiling, R**, et al. Whole-body bone marrow MRI in patients with metastatic disease to the skeletal system. *J Comput Assist Tomo*. 1999; 23: 123–129. DOI: <http://dx.doi.org/10.1097/00004728-199901000-00026>
25. **Flickinger, FW and Sanal, SM**. Bone marrow MRI: techniques and accuracy for detecting breast cancer metastases. *Magn Reson Imag*. 1994; 12: 829–835. DOI: [http://dx.doi.org/10.1016/0730-725X\(94\)92023-0](http://dx.doi.org/10.1016/0730-725X(94)92023-0)
26. **Walker, R, Kessar, P, Blanchard, R**, et al. Turbo STIR magnetic resonance imaging as a whole-body screening tool for metastases in patients with breast carcinoma: preliminary clinical experience. *J Magn Reson Imag*. 2000; 11: 343–350. DOI: [http://dx.doi.org/10.1002/\(SICI\)1522-2586\(200004\)11:4<343::AID-JMRI1>3.0.CO;2-P](http://dx.doi.org/10.1002/(SICI)1522-2586(200004)11:4<343::AID-JMRI1>3.0.CO;2-P)
27. **Lecouvet, FE**. Whole-Body MR Imaging: Musculoskeletal Applications. *Radiology*. 2016; 279: 345–365. DOI: <http://dx.doi.org/10.1148/radiol.2016142084>
28. **Eustace, S, Tello, R, DeCarvalho, V**, et al. A comparison of whole-body turboSTIR MR imaging and planar 99mTc-methylene diphosphonate scintigraphy in the examination of patients with suspected skeletal metastases. *AJR Am J Roentgenol* 1997; 169: 1655–1661. DOI: <http://dx.doi.org/10.2214/ajr.169.6.9393186>
29. **Berkovic, P, De Meerleer, G, Delrue, L**, et al. Salvage stereotactic body radiotherapy for patients with limited prostate cancer metastases: deferring androgen deprivation therapy. *Clin Genitourin Canc*. 2013; 11: 27–32. DOI: <http://dx.doi.org/10.1016/j.clgc.2012.08.003>
30. **Jilg, CA, Rischke, HC, Reske, SN**, et al. Salvage lymph node dissection with adjuvant radiotherapy for nodal recurrence of prostate cancer. *J Urol*. 2012; 188: 2190–2197. DOI: <http://dx.doi.org/10.1016/j.juro.2012.08.041>
31. **Larbi, A, Dallaudiere, B, Pasoglou, V**, et al. Whole body MRI (WB-MRI) assessment of metastatic spread in prostate cancer: Therapeutic perspectives on targeted management of oligometastatic disease. *The Prostate*. 2016; 76: 1024–1033. DOI: <http://dx.doi.org/10.1002/pros.23196>
32. **Heidenreich, A**. Identification of high-risk prostate cancer: role of prostate-specific antigen, PSA doubling time, and PSA velocity. *Eur Urol*. 2008; 54: 976–977; discussion 978–979. DOI: <http://dx.doi.org/10.1016/j.eururo.2008.06.077>
33. **Heidenreich A, Bastian, PJ, Bellmunt, J**, et al. EAU guidelines on prostate cancer. Part II: Treatment of advanced, relapsing, and castration-resistant prostate cancer. *Eur Urol* 2014; 65:467–479. DOI: <http://dx.doi.org/10.1016/j.eururo.2013.11.002>
34. **Heidenreich, A, Bellmunt, J, Bolla M**, et al. EAU guidelines on prostate cancer. Part 1: screening, diagnosis, and treatment of clinically localised disease. *Eur Urol*. 2011; 59: 61–71. DOI: <http://dx.doi.org/10.1016/j.eururo.2010.10.039>
35. **Pasoglou, V, Larbi, A, Collette, L**, et al. One-step TNM staging of high-risk prostate cancer using magnetic resonance imaging (MRI): toward an upfront simplified “all-in-one” imaging approach? *The Prostate*. 2014; 74: 469–477. DOI: <http://dx.doi.org/10.1002/pros.22764>
36. **Shreve, PD, Grossman, HB, Gross, MD**, et al. Metastatic prostate cancer: initial findings of PET with 2-deoxy-2-[F-18]fluoro-D-glucose. *Radiology*. 1996; 199: 751–756. DOI: <http://dx.doi.org/10.1148/radiology.199.3.8638000>
37. **Ghosh, A and Heston, WD**. Tumor target prostate specific membrane antigen (PSMA) and its regulation in prostate cancer. *J Cellular Biochem*. 2004; 91: 528–539. DOI: <http://dx.doi.org/10.1002/jcb.10661>
38. **Afshar-Oromieh, A, Haberkorn, U, Schlemmer, HP**, et al. Comparison of PET/CT and PET/MRI hybrid systems using a 68Ga-labelled PSMA ligand for the diagnosis of recurrent prostate cancer: initial experience. *Eur J Nucl Med Mol Im*. 2014; 41: 887–897. DOI: <http://dx.doi.org/10.1007/s00259-013-2660-z>
39. **Afshar-Oromieh, A, Zechmann, CM, Malcher, A**, et al. Comparison of PET imaging with a (68)Ga-labelled PSMA ligand and (18)F-choline-based PET/CT for the diagnosis of recurrent prostate cancer. *Eur J Nucl Med Mol Im*. 2014; 41: 11–20. DOI: <http://dx.doi.org/10.1007/s00259-013-2525-5>
40. **Afshar-Oromieh, A, Malcher, A, Eder, M**, et al. PET imaging with a [68Ga]gallium-labelled PSMA ligand for the diagnosis of prostate cancer: biodistribution in humans and first evaluation of tumour lesions. *Eur J Nucl Med Mol Im*. 2013; 40: 486–495. DOI: <http://dx.doi.org/10.1007/s00259-012-2298-2>
41. **Afshar-Oromieh, A, Avtzi, E, Giesel, FL**, et al. The diagnostic value of PET/CT imaging with the (68)Ga-labelled PSMA ligand HBED-CC in the diagnosis of recurrent prostate cancer. *Eur J Nucl Med Mol Im*. 2015; 42: 197–209. DOI: <http://dx.doi.org/10.1007/s00259-014-2949-6>
42. **Pasoglou, VMN, Tombal, B, Jamar, F and Lecouvet, FE**. wbMRI to detect bone metastases: critical review on diagnostic accuracy and comparison to other imaging modalities. *Clin Translat Im*. 2015; 3: 141–157. DOI: <http://dx.doi.org/10.1007/s40336-015-0120-4>
43. **Pasoglou, V, Michoux, N, Peeters, F**, et al. Whole-body 3D T1-weighted MR imaging in patients with prostate cancer: feasibility and evaluation in screening for metastatic disease. *Radiology*. 2015; 275: 155–166. DOI: <http://dx.doi.org/10.1148/radiol.14141242>

44. **Nelson, JB, Love, W, Chin, JL**, et al. Phase 3, randomized, controlled trial of atrasentan in patients with nonmetastatic, hormone-refractory prostate cancer. *Cancer*. 2008; 113: 2478–2487. DOI: <http://dx.doi.org/10.1002/cncr.23864>
45. **Scher, HI, Fizazi, K, Saad, F**, et al. Increased survival with enzalutamide in prostate cancer after chemotherapy. *New Engl J Med* 2012; 367: 1187–1197. DOI: <http://dx.doi.org/10.1056/NEJMoa1207506>
46. **Hansen, J, Auprich, M, Ahyai, SA**, et al. Initial prostate biopsy: development and internal validation of a biopsy-specific nomogram based on the prostate cancer antigen 3 assay. *Eur Urol* 2013; 63: 201–209. DOI: <http://dx.doi.org/10.1016/j.eururo.2012.07.030>

How to cite this article: Pasoglou, V, Michoux, N, Tombal, B and Lecouvet, F 2016 Optimising TNM Staging of Patients with Prostate Cancer Using WB-MRI. *Journal of the Belgian Society of Radiology*, 100(1): 101, pp. 1–11, DOI: <http://dx.doi.org/10.5334/jbr-btr.1209>

Published: 19 November 2016

Copyright: © 2016 The Author(s). This is an open-access article distributed under the terms of the Creative Commons Attribution 4.0 International License (CC-BY 4.0), which permits unrestricted use, distribution, and reproduction in any medium, provided the original author and source are credited. See <http://creativecommons.org/licenses/by/4.0/>.

]u[*Journal of the Belgian Society of Radiology* is a peer-reviewed open access journal published by Ubiquity Press.

OPEN ACCESS 