



Whole-body MRI to assess bone involvement in prostate cancer and multiple myeloma: comparison of the diagnostic accuracies of the T1, short tau inversion recovery (STIR), and high b-values diffusion-weighted imaging (DWI) sequences

Ahmed Larbi¹ · Patrick Omoumi² · Vassiliki Pasoglou¹ · Nicolas Michoux¹ · Perrine Triqueneaux¹ · Bertrand Tombal³ · Catherine Cyteval⁴ · Frédéric E. Lecouvet¹

Received: 10 July 2018 / Revised: 7 September 2018 / Accepted: 24 September 2018
© European Society of Radiology 2018

Abstract

Purpose To compare the diagnostic accuracy of whole-body T1, short tau inversion recovery (STIR), high b-value diffusion-weighted imaging (DWI), and sequence combinations to detect bone involvement in prostate cancer (PCa) and multiple myeloma (MM) patients.

Materials and methods We included 50 consecutive patients with PCa at high risk for metastasis and 47 consecutive patients with a histologically confirmed diagnosis of MM who received whole-body MRI at two institutions from January to December 2015. Coronal T1, STIR, and reconstructed coronal high b-values DWI were obtained for all patients. Two musculoskeletal radiologists read individual sequences, pairs of sequences (T1-DWI, T1-STIR, and STIR-DWI), and all combined (T1-STIR-DWI) to detect bone involvement. Receiver operating characteristic curve analysis was used to assess diagnostic performance according to a “best valuable comparator” combining baseline and 6-month imaging and clinical and biological data. Interobserver agreement was calculated.

Results Interobserver agreement for individual and combined MRI sequences was very good in the PCa group and ranged from good to very good in the MM group (0.76–1.00). In PCa patients, T1-DWI, T1-STIR, and T1-STIR-DWI showed the highest performance (sensitivity = 100% [95% CI = 90.5–100%], specificity = 100% [75.3–100%]). In MM patients, the highest performance was achieved by T1-STIR-DWI (sensitivity = 100% [88.4–100%], specificity = 94.1% [71.3–100%]). T1-STIR-DWI significantly outperformed all sequences ($p < 0.05$) except T1-DWI ($p = 0.49$).

Conclusion In PCa patients, a combination of either T1-DWI or T1-STIR sequences is not inferior to a combination of three sequences to detect bone metastases. In MM, T1-STIR-DWI and T1-DWI had the highest diagnostic performance for detecting bone involvement.

Key Points

- The sequences used in Whole Body MRI studies to detect bone involvement in prostate cancer and myeloma were evaluated.
- In prostate cancer, any pairwise combinations of T1, STIR, and DWI have high diagnostic value.
- In myeloma, the combinations T1-STIR-DWI or T1-DWI sequences should be used.

Keywords Magnetic resonance imaging · Whole body imaging · Prostate cancer · Multiple myeloma · Bone marrow diseases

✉ Frédéric E. Lecouvet
frederic.lecouvet@uclouvain.be

¹ Department of Radiology, Institut de Recherche Expérimentale et Clinique (IREC), Cliniques Universitaires Saint Luc, Université catholique de Louvain (UCLouvain), Brussels, Belgium

² Department of Radiology, CHUV, Lausanne, Switzerland

³ Division of Urology, IREC, Cliniques Universitaires Saint Luc, UCLouvain, Brussels, Belgium

⁴ Department of Radiology, Faculté de médecine de Montpellier/Nîmes, Hôpital Lapeyronie, Montpellier, France

Abbreviations

ADC	Apparent diffusion coefficient
AUC	Area under the receiver operating characteristic curve
BVC	Best valuable comparator
CI	Confidence interval
DWI	Diffusion-weighted imaging
MM	Multiple myeloma
PCa	Prostate cancer
PET	Positron emission tomography
PSA	Prostate-specific antigen
ROC	Receiver operating characteristic
STIR	Short tau inversion recovery

Introduction

Recent years have seen an increase in the use of whole-body MRI for detecting bone involvement in cancers with frequent bone metastasis, like prostate cancer (PCa) [1, 2], and in hematologic malignancies with frequent bone involvement, like multiple myeloma (MM) [2–6]. Whole-body MRI allows early detection of bone metastases and MM lesions by showing bone marrow invasion by malignant cells before bone remodeling occurs and subsequently becomes visible as osteosclerosis or osteolysis on conventional imaging (bone scintigraphy, radiographic skeletal surveys) [7–9].

Current guidelines recommend the use of multiple sequences in whole-body MRI, thereby providing a combination of anatomic and functional information [10, 11]. However, the respective diagnostic effectiveness of T1-weighted (T1), short tau inversion recovery (STIR), and diffusion-weighted imaging (DWI) remains unknown, and there is no consensus on the optimal protocol. Hence, heterogeneity exists among whole-body MRI protocols that vary depending on the institution, country, and target cancer [12]. Early studies included only coronal STIR sequences [13]. Most teams currently use coronal or axial T1 or STIR [14–17], though additional sagittal sequences are often obtained to optimize spinal lesion detection [14, 15, 18]. The addition of DWI sequences in the last decade has added functional information to MRI protocols, and the use of high b-value MR images has increased the sensitivity of the technique for detecting bone and extraskelletal disease [1, 16, 19–21].

The determination of the combination of sequences that reach the best diagnostic accuracy and the elimination of superfluous sequences are key questions for the large-scale implementation of whole-body MRI into clinical practice and workflow optimization [4, 11]. PCa and MM were chosen for this study because they are two of the most common and validated oncologic indications of whole-body MRI. In PCa, whole-body MRI emerged as an imaging method of choice thanks to its superiority over previously used modalities (mainly bone scintigraphy), as validated through multiple

studies and meta-analyses [12, 22]. In MM, whole-body MRI is a diagnostic modality recommended by national and international authorities [4, 5, 23]. There are little data about the respective effectiveness of T1, STIR, and DWI to detect bone involvement on whole-body MRI. Knowing the individual performances of these sequences would help build target malignancy-specific protocols and decrease the time needed for MRI examinations [11, 24].

The purpose of this study was to compare the diagnostic accuracy of whole-body T1, STIR, high b-value DWI, and sequence combinations to detect bone involvement in PCa and MM.

Materials and methods

Patients

This two-center study was approved by our institution's ethics committee, which did not require informed consent for the retrospective review of prospectively acquired data. Between January and December 2015, 50 consecutive patients with PCa at high risk for metastasis according to published criteria (newly diagnosed cancer with ≥ 20 ng/ml prostate-specific antigen (PSA), Gleason score ≥ 8 , Union for International Cancer Control (UICC) clinical T stage 3 or 4, or suspicion of biochemical recurrence with a PSA doubling time ≤ 12 months) [25–27] were prospectively enrolled at the Cliniques Universitaires Saint Luc, Brussels, Belgium. During the same period at the Hôpital Lapeyronie, Montpellier, France, 50 consecutive patients with newly diagnosed and histologically proven MM were approached prospectively and 47 enrolled (2 participants were excluded due to claustrophobia, and 1 did not complete the MRI exam). All 97 patients were examined using a whole-body MRI protocol described below.

MRI protocol

The MRI studies were performed using 1.5-T MR magnets (PCa cohort: Achieva, Philips Medical Systems, Best; MM cohort: Magnetom Avanto, Siemens Healthineers). Patients were placed on the imaging table headfirst in the supine position and covered with head, neck, and spine coils and two 6-element body matrix coils. After acquiring five stacks of images in the coronal (T1 and STIR) and axial plane (DWI), a single stack of coronal whole-body images was reconstructed using the post-processing software provided by the manufacturers. For DWI, high b-value images (800 s/mm^2) were reconstructed in the coronal plane. No contrast medium was administered. The imaging parameters are detailed in Table 1. All images were read on PACS workstations (Carestream Vue; Carestream Health).

Table 1 MR imaging parameters

Parameter	T1 (Siemens)	T1 (Philips)	STIR (Siemens)	STIR (Philips)	DWI (Siemens)	DWI (Philips)
Plane	Coronal	Coronal	Coronal	Coronal	Transverse	Transverse
Phase encoding direction	Right-left	Right-left	Feet-head	Feet-head	Anterior-posterior	Anterior-posterior
Field of view, mm	265	265	265	265	265	265
Matrix	384 × 307	208 × 287	256 × 320	336 × 120	112 × 63	108 × 63
Slice thickness, mm	4	4	4	4	5	5
Interslice gap, mm	1	1	1	1	0	0
Number of slices	30	30	30	30	30	30
Number of averages	1	1	2	2	1	1
TR, ms	550	537	3200	4358	3100	3134
TE, ms	15	18	50	64	63	64
TSE factor	4	7	17	30	—	—
TI, ms	—	—	150	150	150	150
Fat suppression technique	—	—	STIR	STIR	STIR	STIR
b-values, s/mm ²	—	—	—	—	0–800	0–800
Acquisition time*	4 min 55 s	4 min 5 s	6 min 52 s	6 min 30 s	10 min 20 s	10 min 25 s

DWI high b-value diffusion-weighted imaging sequence, *STIR* short tau inversion recovery sequence, *T1* T1-weighted sequence, *TE* echo time, *TI* inversion time, *TR* repetition time; *TSE* turbo spin echo

*Time to image all stations for each sequence

MRI readings

Two musculoskeletal radiologists with 8 and 12 years of whole-body MRI experience performed all readings, in consensus. To assess interobserver agreement, 20 PCa and 20 MM patients were randomly selected and separately read by both observers.

The presence of bone involvement was assessed using the individual sequences (T1, STIR, DWI), the pairs of sequences (T1-DWI, T1-STIR, STIR-DWI), and all sequences together (T1-STIR-DWI), successively. Individual sequences and combinations of sequences were reviewed separately, in a random order and at 1-month intervals, to avoid any recall bias. The readers were blinded to patient identity, status, and clinical and biological data.

Determination of bone involvement

The patterns of bone marrow involvement were classified according to widely accepted categories [28, 29]. Normal marrow was defined on T1 as the homogeneous signal intensity that was higher than that of discs and muscles, homogeneous low signal intensity on STIR, and very low to absent signal intensity on DWI [14, 30, 31].

A focal bone marrow lesion (focal bone metastasis in PCa or focal plasmocytoma in MM) was defined by low signal intensity on T1 (lower than or equal to the signal intensity of discs or muscles) and intermediate to high signal intensity on STIR. On DWI, a focal lesion was defined by an area with high signal intensity on high-b-value images [7, 32, 33]. To

avoid partial-volume artifacts and in accordance with previous recommendations [32], the minimal lesion diameter was 10 mm, corresponding to twice the slice thickness.

Diffuse marrow infiltration (diffuse metastatic disease in PCa and diffuse bone involvement in MM) was defined by the homogeneous low signal intensity of the bone marrow on T1, which was similar to or lower than the signal intensity of discs and muscles, intermediate to high signal intensity of the marrow on STIR, and high signal intensity of the marrow on high-b-value images [7, 14, 31]. A fourth pattern of infiltration, the “salt-and-pepper” pattern, was considered in MM, defined by the presence of innumerable unmeasurable tiny foci with low signal intensity on T1 and intermediate to high signal intensity on STIR [29, 34].

Reference standard

In addition to whole-body MRI, all patients underwent routine examinations. In PCa patients, ^{99m}technetium bone scintigraphy was performed to detect bone metastases, followed by targeted radiographs of equivocal foci with increased uptake if bone scintigraphy was non-diagnostic, and abdominopelvic CT was performed for lymph node staging. These examinations were performed at baseline and at the 6-month follow-up evaluation. In MM patients, a radiographic skeletal survey was performed at diagnosis and repeated at the six-month follow-up evaluation.

The reference standard—defined as the best valuable comparator (BVC)—for bone involvement was constructed in consensus by the readers along with a third reader (musculoskeletal

radiologist with 15-year experience), and with the referring uro-oncologist and hematologist. This BVC included (1) the review of all baseline and follow-up routine imaging examinations and biological and histological data and (2) the consensual reading of all available MRI sequences of a given patient obtained at baseline, along with the prospectively obtained 6-month follow-up examination. This BVC represents the best achievable evidence in the absence of systematic histologic evidence and was used in previous studies [26, 35].

Interpreting false-positive and false-negative findings

False-positive and false-negative findings of any reading were assessed during the consensus reading by three readers and categorized according to published criteria [7, 17, 30, 31]. False-positive findings were categorized as resulting either from benign conditions (degenerative disease, vertebral hemangioma, fracture, focal bone marrow hyperplasia, and diffuse heterogeneous or hyperplastic bone marrow) or from technical causes (susceptibility artifacts and “thoracic spine” artifacts).

False-negative findings were categorized as resulting either from a missed malignancy (sclerotic lesions, poor contrast between lesions and surrounding hypercellular bone marrow, MM lesions with a spontaneously high signal intensity on T1, difficult anatomy like ribs and pelvis) or from technical causes (peripheral location in the explored field and partial volume artifacts).

Statistical analysis

Interobserver agreement between the two readers was assessed with two samples of 20 patients (20 randomly selected PCa patients and 20 randomly selected MM patients) to calculate weighted Cohen's κ coefficient for each sequence individually and for each combination. The strength of agreement was interpreted using the Landis and Koch scale as follows: $\kappa < 0$: poor agreement; $0 < \kappa \leq 0.20$: slight agreement; $0.21 < \kappa \leq 0.40$: fair agreement; $0.41 < \kappa \leq 0.60$: moderate agreement; $0.61 < \kappa \leq 0.80$: good agreement; and $\kappa \geq 0.81$: very good agreement [36].

A receiver operating characteristic (ROC) analysis was performed to assess the performance of each individual sequence and combination of MR sequences for identifying patients with bone involvement according to the BVC. The area under the ROC curve (AUC), sensitivity, and specificity with 95% confidence intervals (CIs) were calculated. Finally, pairwise comparisons of the AUC values were performed to rank the individual MR sequences and combinations of MR sequences according to diagnostic accuracy, using a chi-squared test of equality of ROC curves' areas [37]. A p value < 0.05 indicates statistical significance for all tests. All tests were performed using MedCalc version 12.7 Software.

Results

Demographics and disease status according to the reference standard

Fifty PCa patients at high risk for metastasis were enrolled (50 men; mean age, 67 ± 10 years; range, 59–87 years). Forty patients had newly diagnosed disease with high risk of metastasis based on a Gleason score ≥ 8 and/or ≥ 20 ng/ml PSA; 10 patients had PSA recurrence with a PSA doubling time ≤ 12 months after radical treatment or were receiving androgen-deprivation therapy. According to the reference standard, 38 of 50 patients (76%) had bone metastases (Fig. 1). Of these 38 patients, 34 (89.5%) had focal lesions and 4 (10.5%) had diffuse bone marrow involvement.

Forty-seven patients with histologically proven, newly diagnosed MM were enrolled (27 women and 20 men; mean age, 62.5 ± 9 years; range, 47–90 years). According to the reference standard, 31 of 47 patients (66%) had bone marrow involvement on MRI (Fig. 2). Among these patients, 23 (74%) had focal lesions, 5 (16%) had diffuse bone marrow involvement, and 3 (10%) had a salt-and-pepper pattern.

Interobserver agreement

In the subset of 20 PCa patients, inter-observer variability for the detection of bone metastases on all sequences was in the very good range. In the subset of 20 MM patients, inter-observer variability for the detection of bone involvement on all sequences ranged from good to very good (Table 2).

Diagnostic performance

Results on diagnostic performance of sequences and combinations of sequences for PCa and MM are detailed in Table 3.

For PCa, the highest performance (Se = 100%, 95% CI [90.5–100.0]; Sp = 100% [75.3–100.0]; AUC = 1.00 [0.93–1.00]) was achieved by the combinations of T1-DWI and T1-STIR and the combination of all sequences read together. There was no statistically significant difference between protocols (all $p \geq 0.07$).

For MM, the highest performance was achieved by the combination of all sequences (Se = 100%, 95% CI [88.4–100.0]; Sp = 94.12% [71.3–99.9]; AUC = 0.97 [0.87–0.99]). The reading of the combination of all sequences showed statistically significantly better performance than the reading of individual sequences or pair of sequences (all $p \leq 0.04$), except for the combined reading of T1-DWI ($p = 0.49$). The pair T1-DWI was superior to the T1 and DWI sequences read individually ($p = 0.01$ and $p = 0.03$, respectively).

Fig. 1 Whole-body MR examination in a 50-year-old man with newly diagnosed prostate cancer illustrates agreement between sequences. **a** Coronal T1-weighted and **b** STIR images, and **c** reconstructed coronal maximal intensity projection (MIP) view from DWI (inverted grayscale, $b = 800 \text{ s mm}^{-2}$) show multiple areas typical for bone metastases (arrows)



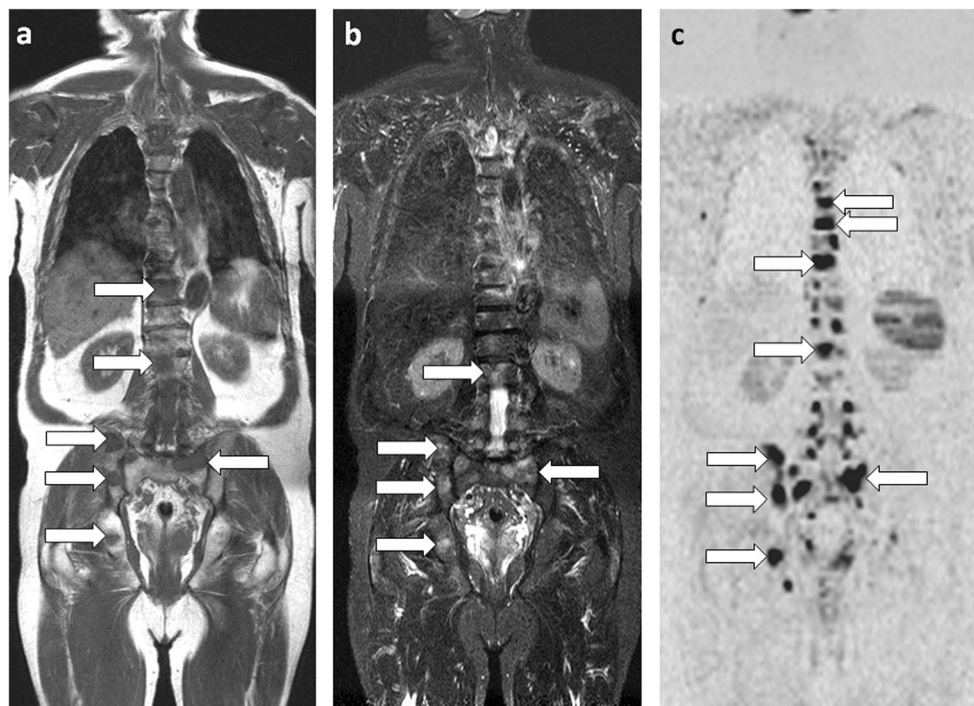

False-positive and false-negative findings

Table 4 details the number and causes of the false-positive and false-negative findings. In PCa patients, T1, DWI, and STIR-DWI each yielded one false positive. In MM patients, T1 yielded six false positives, DWI yielded five false positives, and STIR, T1-STIR, and STIR-DWI each yielded three false

positives (Fig. 3). T1-DWI and T1-STIR-DWI each yielded one false positive.

In PCa patients, STIR yielded three false negatives (Fig. 4). STIR-DWI yielded two false negatives. DWI yielded one false negative (Fig. 5). In MM patients, T1 yielded five false negatives. DWI, STIR, T1-STIR, T1-DWI, and STIR-DWI each yielded two false negatives. T1-STIR-DWI yielded no false negative.

Fig. 2 Whole-body MR examination in a 60-year-old man with newly diagnosed multiple myeloma illustrates agreement between sequences. **a** Coronal T1-weighted and **b** STIR images, and **c** reconstructed coronal MIP view from DWI (inverted grayscale, $b = 800 \text{ s mm}^{-2}$) show multiple areas of low signal typical for myeloma foci (arrows)

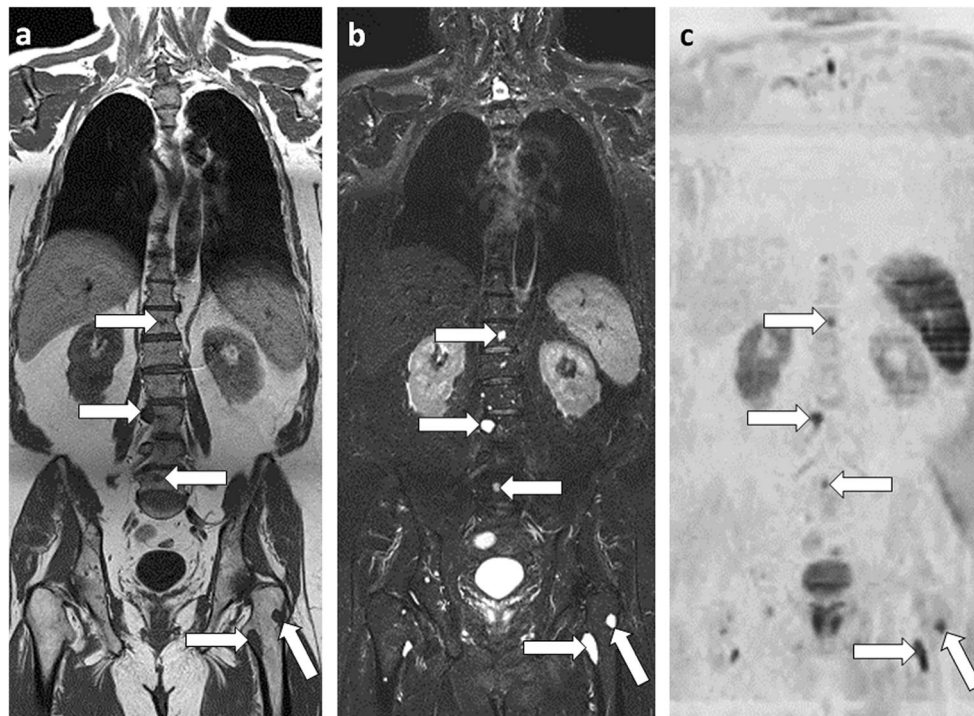

Table 2 Reproducibility of MRI readings in 20 randomly selected patients with prostate cancer and 20 randomly selected patients with multiple myeloma

Sequence	Prostate cancer		Multiple myeloma	
	kappa	95% CI	kappa	95% CI
T1	0.86	0.59–1.00	0.90	0.70–1.00
STIR	1.00	1.00–1.00	0.88	0.67–1.00
DWI	0.87	0.67–1.00	1.00	1.00–1.00
STIR-DWI	1.00	1.00–1.00	0.90	0.70–1.00
T1-STIR	1.00	1.00–1.00	0.76	0.48–1.00
T1-DWI	0.86	0.55–1.00	1.00	1.00–1.00
T1-STIR-DWI	0.88	0.64–1.00	1.00	1.00–1.00

Results are kappa values followed by 95% confidence intervals (CI)

DWI high b-value diffusion-weighted imaging sequence, *STIR* short tau inversion recovery sequence, *T1* T1-weighted sequence

Discussion

Our study suggests that the performance of a combination of two sequences (T1-DWI and T1-STIR) is similar to that of the entire set of sequences in detecting bone marrow involvement caused by PCa. In MM, T1-STIR-DWI achieved the best diagnostic accuracy but was not superior to T1-DWI to detect bone marrow involvement caused by MM.

In PCa, individual sequences already had high diagnostic value, and the combination of T1-DWI and T1-STIR was sufficient for detecting bone metastases, with no added value provided by a

combined reading of the three sequences T1-STIR-DWI. Among the individual sequences, STIR had a low sensitivity, as sclerotic, fibrotic, and poorly hydrated bone metastases from PCa may be occult on STIR [20]. Difficulty in detecting sclerotic lesions has also been reported for DWI because of their low apparent diffusion coefficient [24]. Our results suggest that the use of T1-DWI or T1-STIR allows achieving the same performance as a set of the three sequences together (T1-STIR-DWI) in whole-body MRI protocols used to assess PCa. T1-DWI might be preferable to T1-STIR because it combines a morphologic sequence (T1) and a functional sequence (DWI) and allows the detection of abnormal lymph nodes usually done on DWI [14]. The false-positive findings of DWI used alone have been reported, explaining the lower specificity of the technique contrasting with its high sensitivity, and the need to correlate observations made on DWI to anatomic sequences [38].

In MM patients, the individual sequences showed significantly lower diagnostic performance than the combination of sequences in detecting bone involvement, with T1 showing the lowest diagnostic value. T1-STIR and STIR-DWI combinations showed significantly lower performance than the combination of T1-STIR-DWI. T1-STIR-DWI achieved the best diagnostic value, but was not significantly superior to the combination of T1-DWI. There are several explanations for the reduced accuracy of individual MRI sequences for diagnosing MM, even when used in combination. MM may be occult at diagnosis, and bone marrow will appear normal on MRI, in 50%–75% of patients with an untreated, early form of MM, and in more than 20% of patients with advanced MM. This

Table 3 Diagnostic performance of individual sequences and combination of sequences for detecting bone involvement in 50 prostate cancer patients and 47 multiple myeloma patients

Sequences	Sensitivity	95% CI	Specificity	95% CI	AUC	95% CI	TP	FP	FN	TN
Prostate cancer										
T1	100	90.5–100.0	92.31	64.0–99.8	0.96	0.86–0.99	37	1	0	12
STIR	91.89	78.1–98.3	100	75.3–100.0	0.96	0.86–0.99	34	0	3	13
DWI	97.30	85.8–99.9	92.31	64.0–99.8	0.95	0.85–0.99	36	1	1	12
STIR/DWI	97.30	85.8–99.9	92.31	64.0–99.8	0.95	0.85–0.99	36	1	1	12
T1/STIR	100	90.5–100.0	100	75.3–100.0	1.00	0.93–1.00	37	0	0	13
T1/DWI	100	90.5–100.0	100	75.3–100.0	1.00	0.93–1.00	37	0	0	13
ALL	100	90.5–100.0	100	75.3–100.0	1.00	0.93–1.00	37	0	0	13
Multiple myeloma										
T1	83.33	65.3–94.4	64.71	38.3–85.8	0.74	0.59–0.86	25	6	5	11
STIR	93.33	77.9–99.2	70.59	44.0–89.7	0.82	0.68–0.92	28	5	2	12
DWI	93.33	77.9–99.2	70.59	44.0–89.7	0.82	0.68–0.92	28	5	2	12
STIR/DWI	93.33	77.9–99.2	82.35	56.6–96.2	0.88	0.75–0.96	28	3	2	14
T1/STIR	93.33	77.9–99.2	82.35	56.6–96.2	0.88	0.75–0.96	28	3	2	14
T1/DWI	93.33	77.9–99.2	94.12	71.3–99.9	0.94	0.83–0.99	28	1	2	16
ALL	100	88.4–100.0	94.12	71.3–99.9	0.97	0.874–1.00	30	1	0	16

DWI high b-value diffusion-weighted imaging sequence, *STIR* short tau inversion recovery sequence, *T1* T1-weighted sequence

Table 4 Analysis of the false-positive and false-negative findings of using whole-body MRI to detect bone involvement in 50 metastatic prostate cancer and 47 multiple myeloma patients

	Prostate cancer		Multiple myeloma	
False-positive findings	<i>N</i>	Cause	<i>N</i>	Cause
T1	1	Focal marrow hyperplasia	6	Pelvic fracture (<i>n</i> = 2); rib fracture (<i>n</i> = 1); spine fracture (<i>n</i> = 1); focal marrow hyperplasia (<i>n</i> = 2);
STIR	0		3	Spine hemangioma (<i>n</i> = 1); pelvic fracture (<i>n</i> = 1); degenerative disc disease (<i>n</i> = 1)
DWI	1	Thoracic spine artifact	5	Thoracic spine artifact (<i>n</i> = 1); spine hemangioma (<i>n</i> = 1); spine fracture (<i>n</i> = 1); pelvic fracture (<i>n</i> = 1); degenerative disc disease (<i>n</i> = 1)
T1-STIR	0		3	Rib fracture (<i>n</i> = 1); focal marrow hyperplasia (<i>n</i> = 1); degenerative disc disease (<i>n</i> = 1)
T1-DWI	0		1	Degenerative disc disease
STIR-DWI	1	Spine hemangioma	3	Spine hemangioma (<i>n</i> = 2); degenerative disc disease (<i>n</i> = 1)
T1-STIR-DWI	0		1	Heterogenous hyperplastic marrow
False-negative findings	<i>N</i>	Cause	<i>N</i>	Cause
T1	0		5	Rib lesion (<i>n</i> = 1); spine lesion (<i>n</i> = 2); pelvic lesion (<i>n</i> = 2)
STIR	3	Spinal sclerotic metastasis (<i>n</i> = 2); Pelvic sclerotic metastasis (<i>n</i> = 1)	2	Pelvic lesion (<i>n</i> = 1); rib lesion (<i>n</i> = 1)
DWI	1	Spinal sclerotic metastasis	2	Pelvic lesion (<i>n</i> = 1); rib lesion (<i>n</i> = 1)
T1-STIR	0		2	Pelvic lesion (<i>n</i> = 1); rib lesion (<i>n</i> = 1)
T1-DWI	0		2	Pelvic lesion (<i>n</i> = 1); spine lesion (<i>n</i> = 1)
STIR-DWI	1	Spinal sclerotic metastasis	2	Pelvic lesion (<i>n</i> = 1); rib lesion (<i>n</i> = 1)
T1-STIR-DWI	0		0	

Degenerative disk disease corresponds to juxtafocal bone marrow changes (Modic changes or Schmorl nodes)

DWI high b-value diffusion-weighted imaging, STIR short tau inversion recovery sequence, T1 T1-weighted sequence

normal bone marrow appearance is noted as subtle diffuse infiltration on histological analyses and, along with the salt-and-

pepper pattern, is classically observed in patients with a lower tumor burden than patients with diffuse or focal marrow

Fig. 3 Whole-body MR examination in a 73-year-old man with newly diagnosed myeloma illustrates false-positive findings of the STIR and DWI sequences. **a** Coronal T1-weighted MR image shows a high signal intensity rounded focus typical for a vertebral hemangioma (arrow in **a**). **b** Coronal STIR image and **c** reconstructed coronal MIP view from DWI (inverted grayscale, $b = 800 \text{ s mm}^{-2}$) show rounded area of intermediate signal on STIR (arrow in **b**) and impeded diffusion (arrow in **c**) misinterpreted as a myeloma focus on both sequences

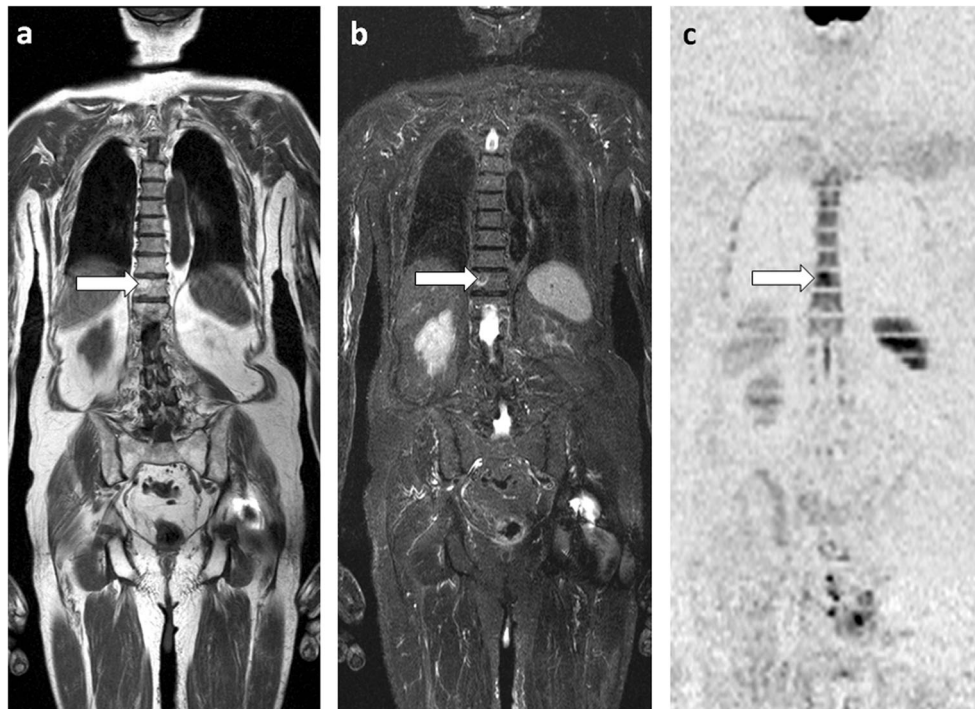

Fig. 4 Whole-body MR examination in a 50-year-old man with newly diagnosed prostate cancer illustrates false-negative finding of the STIR sequence. **a** Coronal T1-weighted MR image and **c** reconstructed coronal MIP view from DWI (inverted grayscale, $b = 800 \text{ s mm}^{-2}$) show area of low signal on T1 (arrow in **a**) and impeded water diffusion on DWI (arrow in **c**) typical for bone metastasis. **b** This lesion was not detected on the coronal STIR MR image

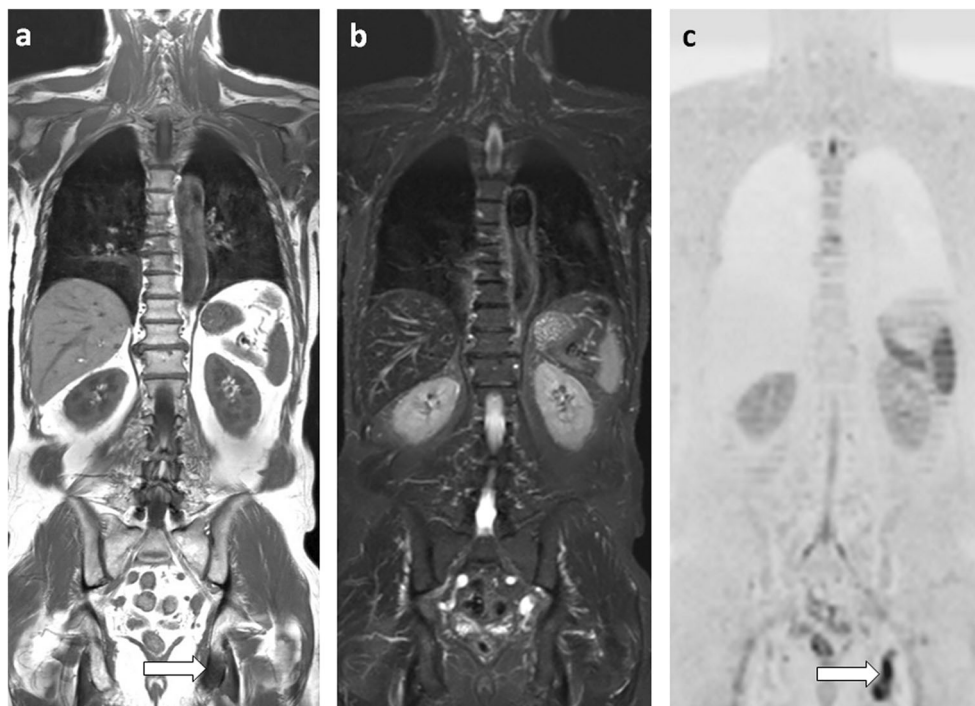

involvement [34]. Moreover, MM involvement may be confused with normal findings because diffuse abnormalities can mimic normal marrow even on DWI, especially when the abnormalities are homogeneous. Finally, MM lesions may present a spontaneously high signal intensity on T1, leading to the poor detection of lesions within the high signal intensity of bone marrow, making T1 less effective at detecting bone involvement

in comparison with other cancers; this is supported in our study by the lower diagnostic performance of the T1 sequence in MM patients compared to PCa patients.

Regarding the false-positive findings, a variety of nonmalignant conditions may present as bone marrow replacement with a low signal intensity on T1, intermediate to high signal intensity on STIR, or high signal intensity on high-b-value DWI

Fig. 5 Whole-body MR examination in a 72-year-old man with newly diagnosed prostate cancer illustrates a false-negative finding of the DWI sequence. **a** Coronal T1-weighted and **b** STIR images show supracentimetric area of low signal intensity within a midthoracic vertebra considered as sclerotic metastasis (arrow in **a** and **b**). **c** Reconstructed coronal MIP view from DWI (inverted grayscale, $b = 800 \text{ s mm}^{-2}$) shows signal void (arrow in **c**) that was not interpreted and the sequence was considered negative



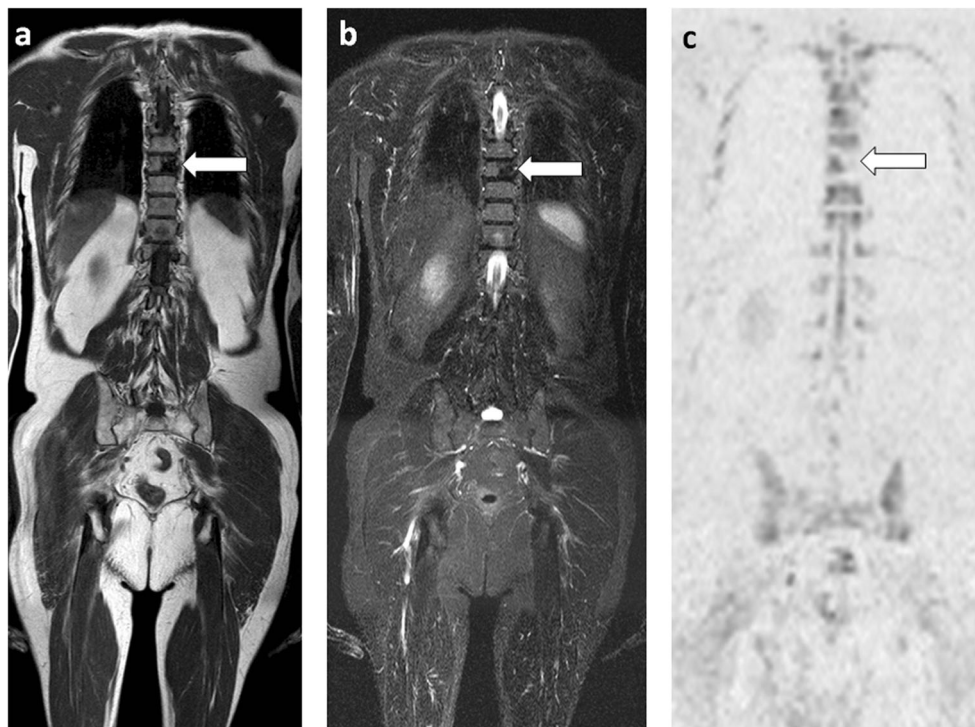

because of impeded diffusion or T2 shine through effect, which makes it difficult to distinguish these conditions from malignant disease. Hemangiomas, degenerative joint disease, bone marrow edema caused by fractures, and benign bone marrow hyperplasia were observed in this series, like in previous studies [17]. The addition of T1 or STIR to DWI reduced the number of false-positive observations in both PCa and MM patients, although not significantly, probably due to limited sample size. Conversely, the false-positive observations noted on the high-b-value DWI images were mitigated by interpreting DWI in combination with morphological imaging, in particular with T1: a lower number of false-positive findings was found using T1-DWI in comparison with only DWI [7, 31].

Regarding the false-negative findings, some lesions were missed because of the lack of contrast between the lesion and surrounding normal bone marrow (e.g., the relatively high signal intensity of some MM lesions on T1, the low signal intensity of some sclerotic bone metastases from PCa on STIR and DWI), or because the lesion was located in anatomic areas difficult to interpret (e.g., the thoracic cage and spine because of motion artifacts, or lesion location at the periphery of the explored field). Again, the combination of sequences minimized false-negative observations, supporting the recommendation to acquire both anatomic and functional sequences in whole-body MRI studies.

Our study has several limitations. First, our sample size may have been too small to confirm some comparisons. Future studies with a larger number of patients are being conducted in a multicentric approach to validate the current results, also with the intent to improve the “ground truth” (comparison with other cutting edge modalities, especially PET scan). Second, body coverage (head to upper thigh) was limited, although the risk of missing significant peripheral metastases in patients with lesions in the central skeleton is very low [32]. Third, we deliberately chose two very different pathologies in order to study the value of whole-body MRI to detect bone lesions: a solid cancer (PCa) and a hematologic cancer (MM). Our findings should not be generalized beyond these conditions. The value of a limited T1-DWI approach should be evaluated in other malignancies, such as breast cancer patients [21]. Fourth, our results obtained on 1.5-T MRI magnets should also be verified on 3-T scanners. Fifth, we did not assess the diagnostic contribution of low b-value DWI images and apparent diffusion coefficient (ADC) maps as part of our study. In daily practice, DWI should be interpreted using low and high b-values and ADC maps. These maps are used for the evaluation of treatment response in bone disease on iterative MR examinations [39]. The availability of these maps may certainly affect the diagnostic specificity of DWI (e.g., recognition of false-positive findings by identifying T2 shine through effect). Not using them might negatively impact the specificity of DWI images read alone and of combined STIR-DWI reading, but not of combined T1-DWI and T1-STIR-DWI readings where anatomic T1 sequences increase the specificity [40]. Finally, the well-known diagnostic

performance of the MRI sequences (alone or in combination) for detecting tumoral involvement in the lymph nodes or other organs (especially for PCa) was not assessed.

In summary, this study suggests that T1-DWI and T1-STIR are sufficient to detect bone metastases in PCa. In MM, the combination T1-STIR-DWI has significantly higher diagnostic performance than all sequences but T1-DWI; this suggests the value of a combined T1-DWI approach for bone screening in PCa and MM.

Of note, the use of DWI instead of STIR in PCa may have additional advantages in the perspective of a “one step—whole-body— all-organ staging” of PCa. First, for the detection of the highly common nodal involvement, keeping in mind the limited diagnostic value of a technique relying on size criteria. Second, for the detection of visceral metastasis, although these are relatively rare. Third, for the evaluation of local disease in the prostatic bed, where the use of high b-value images and ADC is crucial [41]. Finally, both in PCa and in MM, the availability of DWI images and ADC maps would allow comparisons in individual lesion characteristics and global tumor load between examinations performed before and after treatment [39, 42].

Funding This study has received support by Fondation Contre le Cancer, Fondation Saint Luc, and Fonds de Recherche Clinique des Cliniques universitaires Saint Luc (Belgian non-profit organizations).

Compliance with ethical standards

Guarantor The scientific guarantor of this publication is Prof Frédéric Lecouvet.

Conflict of interest The authors of this manuscript declare no relationships with any companies, whose products or services may be related to the subject matter of the article.

Statistics and biometry One of the authors has significant statistical expertise.

Informed consent Written informed consent was waived by the Institutional Review Board.

Ethical approval Institutional Review Board approval was obtained.

Methodology

- Retrospective
- Cross-sectional study
- Multicentre study (two)

References

1. Heusner TA, Kuemmel S, Koeninger A et al (2010) Diagnostic value of diffusion-weighted magnetic resonance imaging (DWI) compared to FDG PET/CT for whole-body breast cancer staging. *Eur J Nucl Med Mol Imaging* 37:1077–1086
2. Walker R, Kessar P, Blanchard R et al (2000) Turbo STIR magnetic resonance imaging as a whole-body screening tool for metastases in

- patients with breast carcinoma: preliminary clinical experience. *J Magn Reson Imaging* 11:343–350
3. Kwee TC, Fijnheer R, Ludwig I et al (2010) Whole-body magnetic resonance imaging, including diffusion-weighted imaging, for diagnosing bone marrow involvement in malignant lymphoma. *Br J Haematol* 149:628–630
 4. Messiou C, Kaiser M (2015) Whole body diffusion weighted MRI—a new view of myeloma. *Br J Haematol* 171:29–37
 5. Dimopoulos MA, Hillengass J, Usmani S et al (2015) Role of magnetic resonance imaging in the management of patients with multiple myeloma: a consensus statement. *J Clin Oncol* 33:657–664
 6. Lee SY, Kim HJ, Shin YR, Park HJ, Lee YG, Oh SJ (2017) Prognostic significance of focal lesions and diffuse infiltration on MRI for multiple myeloma: a meta-analysis. *Eur Radiol* 27:2333–2347
 7. Padhani AR, Koh DM, Collins DJ (2011) Whole-body diffusion-weighted MR imaging in cancer: current status and research directions. *Radiology* 261:700–718
 8. Wu LM, Gu HY, Zheng J et al (2011) Diagnostic value of whole-body magnetic resonance imaging for bone metastases: a systematic review and meta-analysis. *J Magn Reson Imaging* 34:128–135
 9. Lauenstein TC, Goehde SC, Herborn CU et al (2004) Whole-body MR imaging: evaluation of patients for metastases. *Radiology* 233:139–148
 10. Lecouvet FE (2016) Whole-body MR imaging: musculoskeletal applications. *Radiology* 279:345–365
 11. Padhani AR, Lecouvet FE, Tunariu N et al (2017) METastasis reporting and data system for prostate Cancer: practical guidelines for acquisition, interpretation, and reporting of whole-body magnetic resonance imaging-based evaluations of multiorgan involvement in advanced prostate Cancer. *Eur Urol* 71:81–92
 12. Pasoglou V, Michoux N, Tombal B, Jamar F, Lecouvet FE (2015) wbMRI to detect bone metastases: critical review on diagnostic accuracy and comparison to other imaging modalities. *Clin Transl Imaging* 3:141–157
 13. Eustace S, Tello R, DeCarvalho V et al (1997) A comparison of whole-body turboSTIR MR imaging and planar 99mTc-methylene diphosphonate scintigraphy in the examination of patients with suspected skeletal metastases. *AJR Am J Roentgenol* 169:1655–1661
 14. Lecouvet FE, El Mouedden J, Collette L et al (2012) Can whole-body magnetic resonance imaging with diffusion-weighted imaging replace Tc 99m bone scanning and computed tomography for single-step detection of metastases in patients with high-risk prostate cancer? *Eur Urol* 62:68–75
 15. Daldrop-Link HE, Franzius C, Link TM et al (2001) Whole-body MR imaging for detection of bone metastases in children and young adults: comparison with skeletal scintigraphy and FDG PET. *AJR Am J Roentgenol* 177:229–236
 16. Takenaka D, Ohno Y, Matsumoto K et al (2009) Detection of bone metastases in non-small cell lung cancer patients: comparison of whole-body diffusion-weighted imaging (DWI), whole-body MR imaging without and with DWI, whole-body FDG-PET/CT, and bone scintigraphy. *J Magn Reson Imaging* 30:298–308
 17. Ohno Y, Koyama H, Onishi Y et al (2008) Non-small cell lung cancer: whole-body MR examination for M-stage assessment—utility for whole-body diffusion-weighted imaging compared with integrated FDG PET/CT. *Radiology* 248:643–654
 18. Engelhard K, Hollenbach HP, Wohlfart K, von Imhoff E, Fellner FA (2004) Comparison of whole-body MRI with automatic moving table technique and bone scintigraphy for screening for bone metastases in patients with breast cancer. *Eur Radiol* 14:99–105
 19. Takahara T, Imai Y, Yamashita T, Yasuda S, Nasu S, Van Cauteren M (2004) Diffusion weighted whole body imaging with background body signal suppression (DWIBS): technical improvement using free breathing, STIR and high resolution 3D display. *Radiat Med* 22:275–282
 20. Pearce T, Philip S, Brown J, Koh DM, Burn PR (2012) Bone metastases from prostate, breast and multiple myeloma: differences in lesion conspicuity at short-tau inversion recovery and diffusion-weighted MRI. *Br J Radiol* 85:1102–1106
 21. Han SN, Amant F, Michiels K et al (2018) Feasibility of whole-body diffusion-weighted MRI for detection of primary tumour, nodal and distant metastases in women with cancer during pregnancy: a pilot study. *Eur Radiol* 28:1862–1874
 22. Shen G, Deng H, Hu S, Jia Z (2014) Comparison of choline-PET/CT, MRI, SPECT, and bone scintigraphy in the diagnosis of bone metastases in patients with prostate cancer: a meta-analysis. *Skeletal Radiol* 43:1503–1513
 23. NICE (2016) <https://www.nice.org.uk/guidance/ng35/chapter/recommendations>. National Institute for Health and Care Excellence
 24. Messiou C, Collins DJ, Morgan VA, Desouza NM (2011) Optimising diffusion weighted MRI for imaging metastatic and myeloma bone disease and assessing reproducibility. *Eur Radiol* 21:1713–1718
 25. Tombal B, Alcaraz A, James N, Valdagni R, Irani J (2014) Can we improve the definition of high-risk, hormone naive, non-metastatic prostate cancer? *BJU Int* 113:189–199
 26. Lecouvet FE, Geukens D, Stainier A et al (2007) Magnetic resonance imaging of the axial skeleton for detecting bone metastases in patients with high-risk prostate cancer: diagnostic and cost-effectiveness and comparison with current detection strategies. *J Clin Oncol* 25:3281–3287
 27. Heidenreich A, Bastian PJ, Bellmunt J et al (2014) EAU guidelines on prostate cancer. Part 1: screening, diagnosis, and local treatment with curative intent—update 2013. *Eur Urol* 65:124–137
 28. Vanel D, Dromain C, Tardivon A (2000) MRI of bone marrow disorders. *Eur Radiol* 10:224–229
 29. Baur-Melnyk A, Buhmann S, Durr HR, Reiser M (2005) Role of MRI for the diagnosis and prognosis of multiple myeloma. *Eur J Radiol* 55:56–63
 30. Padhani AR, Koh DM (2011) Diffusion MR imaging for monitoring of treatment response. *Magn Reson Imaging Clin N Am* 19:181–209
 31. Koh DM, Blackledge M, Padhani AR et al (2012) Whole-body diffusion-weighted MRI: tips, tricks, and pitfalls. *AJR Am J Roentgenol* 199:252–262
 32. Lecouvet FE, Simon M, Tombal B, Jamart J, Vande Berg BC, Simoni P (2010) Whole-body MRI (WB-MRI) versus axial skeleton MRI (AS-MRI) to detect and measure bone metastases in prostate cancer (PCa). *Eur Radiol* 20:2973–2982
 33. Libshitz HI, Malthouse SR, Cunningham D, MacVicar AD, Husband JE (1992) Multiple myeloma: appearance at MR imaging. *Radiology* 182:833–837
 34. Mouloupoulos LA, Varma DG, Dimopoulos MA et al (1992) Multiple myeloma: spinal MR imaging in patients with untreated newly diagnosed disease. *Radiology* 185:833–840
 35. Maeder Y, Dunet V, Richard R, Becce F, Omoumi P (2017) Bone marrow metastases: T2-weighted Dixon spin-Echo fat images can replace T1-weighted spin-Echo images. *Radiology*. <https://doi.org/10.1148/radiol.2017170325>
 36. Landis JR, Koch GG (1977) The measurement of observer agreement for categorical data. *Biometrics* 33:159–174
 37. DeLong ER, DeLong DM, Clarke-Pearson DL (1988) Comparing the areas under two or more correlated receiver operating characteristic curves: a nonparametric approach. *Biometrics* 44:837–845
 38. Lecouvet FE, Vande Berg BC, Malghem J, Omoumi P, Simoni P (2009) Diffusion-weighted MR imaging: adjunct or alternative to

- T1-weighted MR imaging for prostate carcinoma bone metastases? *Radiology* 252:624
39. Latifoltojar A, Hall-Craggs M, Bainbridge A et al (2017) Whole-body MRI quantitative biomarkers are associated significantly with treatment response in patients with newly diagnosed symptomatic multiple myeloma following bortezomib induction. *Eur Radiol* 27: 5325–5336
 40. Winfield JM, Poillucci G, Blackledge MD et al (2018) Apparent diffusion coefficient of vertebral haemangiomas allows differentiation from malignant focal deposits in whole-body diffusion-weighted MRI. *Eur Radiol* 28:1687–1691
 41. Park SY, Shin SJ, Jung DC et al (2017) PI-RADS version 2: quantitative analysis aids reliable interpretation of diffusion-weighted imaging for prostate cancer. *Eur Radiol* 27:2776–2783
 42. Messiou C, Giles S, Collins DJ et al (2012) Assessing response of myeloma bone disease with diffusion-weighted MRI. *Br J Radiol* 85:e1198–e1203