

Brief Report

Cite this article: Poncelet AJ, Carbonez K, and Rubay JE (2021) Autologous vascularised pericardial flap tunneling technique in Scimitar syndrome repair with dextrocardia: lessons from the Senning procedure. *Cardiology in the Young* 31: 859–861. doi: [10.1017/S1047951120004928](https://doi.org/10.1017/S1047951120004928)

Received: 16 January 2020
Revised: 19 November 2020
Accepted: 21 December 2020
First published online: 15 January 2021

Keywords:

Scimitar syndrome; cardiac congenital-surgery

Author for correspondence: A. Poncelet, MD, PhD, Cardio-Vascular Department, Cliniques Universitaires Saint-Luc, Avenue Hippocrate 10, B - 1200 Bruxelles, Belgium.
Tel.: +32 2 7646107; Fax +32 2 764 8960.
E-mail: alain.poncelet@uclouvain.be

Autologous vascularised pericardial flap tunneling technique in Scimitar syndrome repair with dextrocardia: lessons from the Senning procedure

Alain J. Poncelet¹  , Karlien Carbonez² and Jean E. Rubay¹

¹Department of Cardiovascular and Thoracic Surgery, Cliniques Universitaires Saint-Luc, Bruxelles, Belgium and

²Department of Pediatric Cardiology, Cliniques Universitaires Saint-Luc, Bruxelles, Belgium

Abstract

Scimitar syndrome is a rare variant (5%) of partial abnormal pulmonary venous return. Surgery is required when pulmonary overcirculation is present. Following repair, Scimitar vein stenosis occurs in approximately 20%. We applied a variant of the atrial switch technique using autologous pericardial flap in a patient with Scimitar syndrome and dextrocardia. This tunneling technique allowed tension-free anastomosis and minimal Scimitar vein rotation.

Scimitar syndrome is a rare congenital anomaly. In its complete form, the right hypoplastic lung drains totally into the systemic veins, whereas its lower lobe is supplied by a systemic arterial collateral branch arising from the thoracic or abdominal aorta.¹ Hypoplasia of the pulmonary arteries and abnormal bronchial branching accompany this syndrome.¹

In this brief report, we describe the repair of a Scimitar syndrome associated with dextrocardia using an autologous vascularised pericardial flap tunneling technique.

Materials and methods

Our patient is a 15-year-old Algerian female with a late diagnosis of Scimitar syndrome associated with dextrocardia.

On evaluation, her chest X-ray was suggestive of right-sided Scimitar vein. Cardiac echocardiography demonstrated moderate right ventricular dilatation with preserved function and the absence of atrial septal defect. The left pulmonary veins were normally located, the right Scimitar vein drained in the inferior caval vein with a mild restrictive flow (mean gradient 4mmHg).

At angio-computed tomography scan, the Scimitar vein connected to the inferior caval vein underneath the diaphragm, the right lung was hypoplastic. Its lower lobe was supplied by a systemic arterial branch arising from the thoracic aorta (Fig 1).

Preoperative catheterisation confirmed the absence of pulmonary hypertension. The systemic arterial branch was coil-occluded during the same procedure.

At surgery, as a first step, a 5 cm length muscle-sparing right lateral thoracotomy was performed, allowing the dissection of the triangular ligament, the diaphragm, and the mobilisation of the Scimitar vein. Surgical repair was performed through a sternotomy, under normothermic cardiopulmonary bypass, and femoral venous cannulation for the inferior caval vein drainage.

To allow appropriate surgical exposure in the presence of dextrocardia, two stay sutures were placed on the apex of the left ventricle and on the right atrial wall to allow clockwise heart rotation.

On a beating heart, as originally described by Shumacker,² a pericardial flap was created between the superior and inferior atrio-caval junctions to create a bowl-like pericardial baffle. The right phrenic nerve pedicle was mobilised from its pericardial attachment using bipolar coagulation.

Once the pericardial tunnel was partially created, cardioplegic arrest was performed.

Through a short right atriotomy, a trans-septal approach was used to delineate the precise location of the left atrium within the pericardial baffle. As in any Senning-type repair, the widest incision was made on the left atrial wall near the Sondergaard's groove.

The Scimitar vein was divided at its insertion site on the inferior caval vein. The distal stump was oversawn. The proximal end was rotated toward the pericardial “well” to identify the site of anastomosis. A 2 cm elliptic portion of the pericardium was excised, and a termino-lateral

anastomosis was performed. The repair was completed by trimming the pedicled pericardial flap and suturing it to the epicardial surface of the right atria (Figs 2 and 3a–c).

Post-operative echocardiography demonstrated unrestricted and laminar flow from the Scimitar vein to the left atrium (Fig 3d). The patient was extubated on the first post-operative day. Her intensive care unit stay was 2 days.

Her final cardiac evaluation confirmed unobstructed pulmonary venous pathways.

Discussion

First reported by Neill et al in 1960, Scimitar syndrome is a rare association of congenital cardio-pulmonary anomalies.¹ Its hallmark is an anomalous right pulmonary vein that drains all or part

of the right lung into the inferior caval vein, with this vessel producing the Scimitar sign on the chest radiograph.

Several techniques have been described to redirect the Scimitar vein into the left atrium, including intra-atrial (right) baffling,³ direct reimplantation,⁴ and more recently prosthesis interposition⁵ or pericardial flap tunneling.⁶

Though short-term results are excellent for both intra-atrial baffling and direct reimplantation techniques, long-term studies have demonstrated residual pulmonary vein or systemic venous pathway stenosis ranging from 17 to 50% requiring re-interventions (dilatation or stenting) or reoperations.^{7,8}

The autologous pericardium has been successfully used in total cavo pulmonary connection,⁹ as well as in simple Senning-type repair of late-presenting transposition of great arteries-intact inter-ventricular septum,¹⁰ and in double-switch procedures¹¹ with excellent functional results and low incidence of tunnel stenosis.

We modified the technique described by Lugones et al in 2014, by using a termino-lateral anastomosis which requires only a 45° anterior rotation of the Scimitar vein on its long-axis.

The suboptimal long-term results of well-established techniques of Scimitar vein rerouting justify the search of alternative technique of repair to improve outcome and reduce the rate of re-intervention or reoperations.

Though short-term results appear to be very good with this new technique, additional patients and longer follow-up is required to validate its value as part of the armamentarium to the cardiac congenital surgeon.

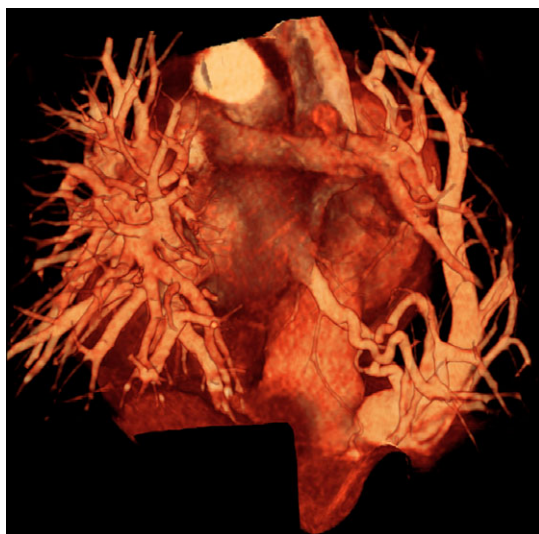

Figure 1. 3D computed tomography scan reconstruction (posterior view) illustrating the Scimitar vein draining into the distal inferior caval vein (supra-hepatic veins not shown)

Acknowledgements. The authors thanks Dr Jérôme Duisit for his drawing skills to generate the brilliant illustration of the technical aspect of the repair.

Financial support. This research received no specific grant from any funding agency, or from commercial or not-for-profit sectors.

Conflict of interest statement. None.

Ethical standards. All patient identifiers were removed from this case report.

Informed consent. Written informed consent was obtained from the patient's parents.

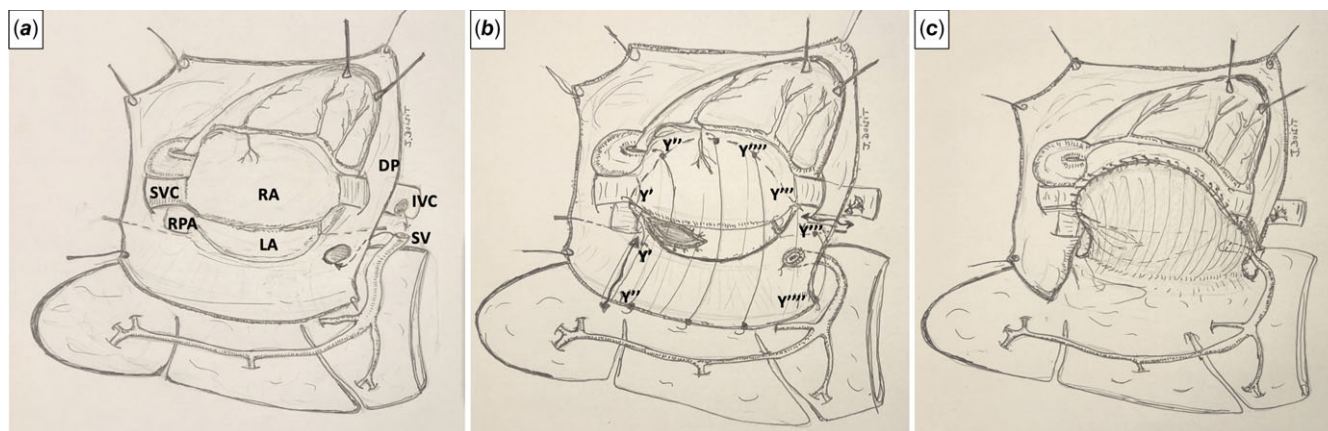

Figure 2. Illustration of the technical aspects to create a bowl-like pedicled autologous pericardial baffle to which the Scimitar vein can be connected with a tension-free anastomosis (DP: diaphragm, IV: inferior caval vein, LA: left atrium, RA: right atrium, RPA: right pulmonary artery, SV: Scimitar vein, SVC: superior caval vein)

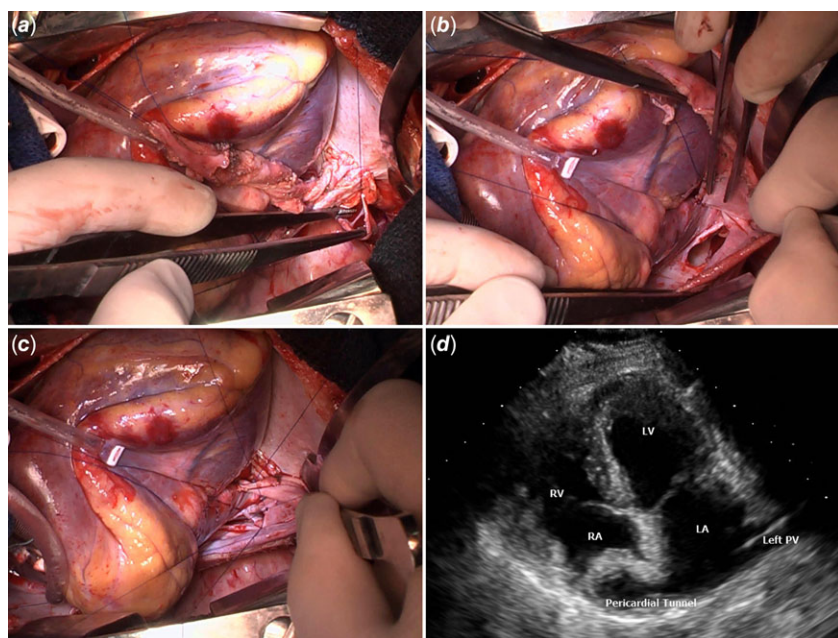

Figure 3. (a) The proximal end of the Scimitar vein was rotated toward the pericardial “well” to identify the site of anastomosis. (b) A 2 cm elliptic portion of the pericardium was excised. (c) a termino-lateral anastomosis of the Scimitar Vein was performed. (d) Post-operative transthoracic echocardiography demonstrating a wide channel towards the left atrium

References

1. Neill CA, Ferencz C, Sabiston DC, Sheldon H. The familial occurrence of hypoplastic right lung with systemic arterial supply and venous drainage “scimitar syndrome”. *Bull Johns Hopkins Hosp* 1960; 107: 1–21.
2. Shumacker HB, Jr. A new operation for transposition of the great vessels. *Surgery* 1961; 50: 773–777.
3. Zubiate P, Kay JH. Surgical correction of anomalous pulmonary venous connection. *Ann Surg* 1962; 156: 234–250.
4. Tornvall SS, Jackson KH, Alwayay JC, Vargas AC, Koch W, Zarate E. Anomalous drainage of the pulmonary veins into the inferior vena cava. Report of an operation. *J Thorac Cardiovasc Surg* 1961; 42: 413–417.
5. Lam TT, Reemtsen BL, Starnes VA, Wells WJ. A novel approach to the surgical correction of Scimitar syndrome. *J Thorac Cardiovasc Surg* 2007; 133: 573–574.
6. Lugones I, Garcia R. A new surgical approach to Scimitar syndrome. *Ann Thorac Surg* 2014; 97: 353–355.
7. Vida VL, Padalino MA, Boccuzzo G et al. Scimitar syndrome: a European Congenital Heart Surgeons Association (ECHSA) multicentric study. *Circulation* 2010; 122: 1159–1166.
8. Dusenbery SM, Geva T, Seale A et al. Outcome predictors and implications for management of Scimitar syndrome. *Am Heart J* 2013; 165: 770–777.
9. Hvass U, Pansard Y, Bohm G, Depoix JP, Enguerrand D, Worms AM. Bicaval pulmonary connection in tricuspid atresia using an extracardiac tube of autologous pediculated pericardium to bridge inferior vena cava. *Eur J Cardiothorac Surg* 1992; 6: 49–51.
10. Rubay JE, de Halleux C, Jaumin P et al. Long-Term follow-up of the Senning operation for transposition of the great arteries in children under 3 months of age. *J Thorac Cardiovasc Surg* 1987; 94: 75–81.
11. Mee RBB. The double switch operation with accent on the Senning component. *Semin Thorac Cardiovasc Surg Pediatr Card Surg Annu.* 2005; 8: 57–65.