

Anomalies of the placenta and umbilical cord in twin gestations

Corinne Hubinont, MD, PhD; Liesbeth Lewi, MD, PhD; Pierre Bernard, MD; Etienne Marbaix, MD, PhD; Frédéric Debiève, MD, PhD; Eric Jauniaux, MD, PhD

With the development of new assisted reproductive techniques (ART) in the late 1970s, multiple gestation pregnancy rates have increased markedly around the world. In the United States, the rate of twin pregnancies has stabilized at 32 per 1000 births in 2006.¹ The latest Centers for Disease Control and Prevention report on ART surveillance indicates that 43% of ART-conceived infants in 2011 in the United States were twins.²

Twinning is associated with higher incidence of perinatal risks for both mothers and fetuses compared to singleton pregnancies. The main risks are early and late miscarriage, pre-eclampsia, antepartum bleeding, postpartum hemorrhage, preterm delivery, intrauterine growth restriction (IUGR), and stillbirths.¹⁻⁵ Twins are also more prone to birth asphyxia, hyaline membrane disease, respiratory disorders, seizures, and long-term developmental morbidity.¹⁻⁵ Prematurity and its complications is the single most important cause of perinatal morbidity and

The frequency of twin gestations has increased over the last few decades, mainly due to maternal age at childbearing, and the use of assisted reproductive technologies. Twins are at higher risk of aneuploidy, structural anomalies, and placental abnormalities. Some of the placental and umbilical cord abnormalities found in twin gestations are nonspecific and can be found in singleton gestations (ie, placenta previa, placental abruption, single umbilical artery, velamentous cord insertion, vasa previa, etc). However, other anomalies are unique to twin gestations, and are mainly associated with monochorionic twins—these include intraplacental anastomosis and cord entanglement. Most of these conditions can be diagnosed with ultrasound. An accurate and early diagnosis is important in the management of twin gestations. Determination of chorionicity, amnionicity, and the identification of placental anomalies are key issues for the adequate management of twin pregnancies. Pathologic placental examination after delivery can help in assessing the presence of placental and umbilical cord abnormalities, as well as providing information about chorionicity and gaining insight into the potential mechanisms of disease affecting twin gestations.

Key words: chorionicity, cord entanglement, discordant growth, fetal placental ratio, intertwin septum, multiple gestation, twin to twin transfusion syndrome, vascular anastomosis, zygosity

mortality in multiple pregnancies.⁶ Overall, perinatal mortality rates are reported to be 4-fold higher for twins than for singletons.^{1,3,5} Most of these complications are directly or indirectly associated with placental or umbilical cord disorders.⁵

Twin pregnancies are obviously at higher risks for birth defects than singleton due to the development of 2 fetuses instead of 1.^{1,5,8} Cohort studies have suggested that in vitro fertilization (IVF) could be associated with higher incidence of birth defects.^{7,8} However, the lack of information on the etiology of the infertility, chorionicity, maternal preexisting medical conditions, parental smoking status, and social environments in most studies hampers the interpretation of the corresponding data.⁷ A recent large Australian cohort study showed that the increased risk of birth defects associated with IVF is no longer significant after adjustment for parental factors.⁸ However, placenta

previa and velamentous cord insertion (VCI) are more common in singleton IVF than in spontaneous pregnancies suggesting the incidence of placental and cord anomalies can be influenced by the mode of conception.^{4,7}

Development, position, and vascularity abnormalities of the placenta and the umbilical cord can impact significantly perinatal morbidity and mortality. The aim of this review is to provide an outline of these anomalies associated with the twinning process and discuss the corresponding pathophysiology and diagnostic features. Most of these pathologies can be diagnosed in utero by routine ultrasound examination and should be an integral part of prenatal investigations in twins.^{4,5,9} For a better understanding of the pathogenesis, it is essential to confirm the prenatal diagnosis with a detailed histopathological placenta examination at birth. Placental and cord pathologies are traditionally divided into primary or

From the Departments of Obstetrics (Drs Hubinont, Bernard, and Debiève) and Pathology (Dr Marbaix), Saint Luc University Hospital, Université de Louvain, Brussels, Belgium; Department of Obstetrics, University Hospitals, Department of Development and Regeneration, Katholieke Universiteit Leuven, Leuven, Belgium (Dr Lewi); and Institute for Women's Health, University College London Medical School, London, United Kingdom (Dr Jauniaux).

Received May 6, 2015; revised June 24, 2015; accepted June 25, 2015.

Drs Hubinont, Bernard, and Debiève are supported by the charity Fetus for Life.

The authors report no conflict of interest.

Corresponding author: Corinne Hubinont, MD, PhD. corinne.hubinont@uclouvain.be

0002-9378/\$36.00

© 2015 Elsevier Inc. All rights reserved.

<http://dx.doi.org/10.1016/j.ajog.2015.06.054>

FIGURE 1
Ultrasound chorionicity diagnosis



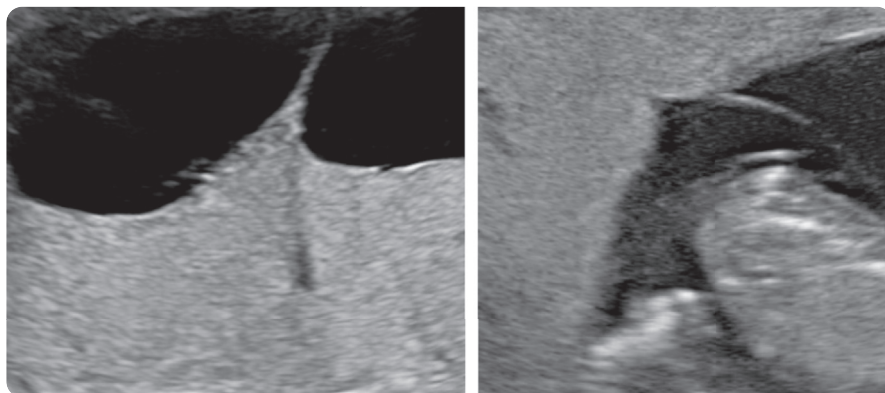

Ultrasound of intertwin membranes at level of placental insertion in dichorionic-diamniotic twins with fused placentas showing lambda sign (*left*) and in monochorionic-monoamniotic pregnancy showing T sign (*right*).

Hubinont. Placental and cord disorders in twin gestations. *Am J Obstet Gynecol* 2015.

congenital anomalies such as tumors and secondary anomalies such as thrombosis. For the purpose of our review, we have analyzed these anomalies according to their specific and nonspecific association with twin pregnancies.

Zygosity vs chorionicity

Zygosity and chorionicity are distinct entities. A dichorionic (DC)-diamniotic (DA) placenta can be found in both monozygotic (MZ) and dizygotic twins

whereas a single or monochorionic (MC) placenta mass is mainly associated with MZ twins.¹⁰ Zygosity or twins classification based on a double or a single fertilization cannot be predicted in DC similar gender twins.¹¹ The low incidence of MZ twinning is constant worldwide and seems independent of environmental factors.^{1,2} However, ART and mainly IVF increase both the incidence of MZ but also MC twins.^{3,4}

Zygosity is generally established postnatally using genetic tests on umbilical cord blood. Quantitative fluorescent polymerase chain reaction amplification of microsatellite markers has been performed antenatally on fetal/placental cells obtained from amniocentesis or chorionic villous sampling for scientific purposes.¹² Noninvasive prenatal determination of twin zygosity using maternal plasma free fetal DNA sequencing similar to that used for the aneuploidy testing has recently been reported.¹³

Independently of the conception mode, the fetal, placental, and cord anomalies risk depends mainly on the chorionicity and amnionicity in twins.^{1,4,5,14} Overall, perinatal mortality is around 11% in MC twins compared to 5.0% in DC twins.^{1,5,14} Monoamniotic (MA) twins are rare (1% of MZ twins) but associated with the highest morbidity

and mortality rate of all different types of twinning.^{9,15,16} An early determination of chorionicity and amnionicity is therefore essential to optimize the management pathways in twin pregnancies.¹⁷⁻²⁰ The optimal window to determine chorionicity in twins with 98% accuracy is at 7-9 weeks of gestation.¹⁸ Accuracy may be higher for DC twins than MC twins and is related to the gestational age at which the sonographic appearance of the amniotic sac develops.

Ultrasound examination of twin pregnancies at 10-14 weeks of gestation predicts chorionicity with a high degree of accuracy using a combination of the number of placentas, lambda and T signs, and intertwin membrane thickness.¹⁷⁻¹⁹ Two distinct placental masses and different fetal gender indicate DC. When only 1 placental mass is visible on ultrasound, the presence of a lambda sign at the insertion of the intertwin membranes is an accurate predictor for DC whereas T sign is the most reliable indicator of MC (Figure 1).¹⁷⁻²⁰ Measurements of the intertwin membrane thickness and membrane layer count are associated with a lower sensitivity and specificity than the ultrasound features used earlier in pregnancy but can be useful to determine chorionicity during the second trimester of pregnancy when the insertion of the intertwin is less clear.²⁰

MA is determined by the absence of a dividing membrane between the amniotic sacs.^{11,15,17} MA should be suspected at 10-14 weeks in the presence of a single amniotic sac and closely inserted umbilical cords (Figure 2). The number of yolk sacs is not always an accurate sonographic sign of amnionicity.^{21,22}

Twin-specific anomalies of the placenta and umbilical cord

Placental vascular anastomoses

Nearly all MC placentas have vascular connections or anastomoses between the 2 umbilical-placental circulations.²³⁻²⁸ Postdelivery placental examination injections studies have shown that they are located either superficially on the fetal surface or more deeply inside the placental mass²⁴⁻²⁷ (Figure 3). Three different types of anastomoses have

FIGURE 2
Ultrasound of monochorionic monoamniotic twin pregnancy



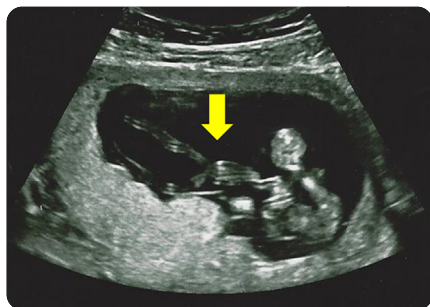

First-trimester ultrasound of monochorionic-monoamniotic twin pregnancy showing single sac and twisted umbilical cords or Y sign (*arrow*).

Hubinont. Placental and cord disorders in twin gestations. *Am J Obstet Gynecol* 2015.

been described: arterioarterial (AA), arteriovenous (AV), and venovenous (VV) (Figure 4).

Their role in twin's morbidity is well established since early studies have suggested that in twin-twin transfusion syndrome (TTTS) there is an important blood flow transfer through unidirectional AV anastomoses with an insufficient compensatory counter-transfusion.^{25,26,28,29}

AA anastomoses. These anastomoses are generally superficial and bidirectional.^{24,27} Their frequency varies but their presence seems to be associated with a protective effect for many of the complications of MC (Figure 4). A recent case-control series has found that AA anastomoses are present in 37% of TTTS placentas compared to 91% in control non-TTTS placentas ($P < .001$).²⁸ AA anastomoses are also less frequent in twin anemia-polycythemia sequence (TAPS). TAPS is a particular form of intertwin transfusion imbalance, which is characterized by a difference in hemoglobin without the amniotic fluid discordance typical for chronic TTTS.³⁰ When AA anastomoses are present in TAPS, they have a smaller diameter than those found in placentas from control twin pregnancies (Figure 5).^{30,31}

AA anastomoses can be demonstrated by color Doppler ultrasound imaging and are characterized by cyclic changes in systolic velocities with intermittent reversal of end-diastolic velocities.^{32,33} A computer model has shown that this typical waveform pattern is the result of 2 opposing pulsatile blood flow waveforms with different velocities and frequencies.³² In TTTS, the survival rate is better when AA anastomoses are present.³³

AA anastomoses may also play a role in the pathophysiology of the twin reversed arterial perfusion sequence, MCMA twinning, and morbidity after intrauterine death of 1 twin.²⁴ In the latter, AA anastomoses are associated with a higher morbidity in the surviving cotwin.³² In twin fetuses presenting with discordant growth with unequally shared placentas, an increase in the AA anastomoses diameter is associated with

a reduced birthweight discordance. This is attributed to a rescue blood transfer through AA anastomoses to the smaller twin.³⁴

AV anastomoses. They are present in 95% of MC placenta, are unidirectional, and are located in the depth of the placenta.^{24,34} When they are unbalanced, AV anastomoses are responsible for the occurrence of the main complications of MC including TTTS, TAPS, and severe growth discordance (Figure 4).²⁵⁻²⁹ In TTTS, there is at least 1 unidirectional AV anastomosis and a paucity of superficial anastomoses.^{25,29,33} Because of their location inside the placental mass, their exact number is difficult to evaluate even under direct fetoscopic vision. This can explain some of the therapeutic failures observed with laser coagulation.²⁴ Postfetoscopy iatrogenic TAPS may result from small (<1 mm) intra-placental AV anastomoses missed by laser coagulation.^{24,31,35} TAPS may be associated with a specific placental feature, a dichotomy with the placental part of the anemic twin appearing hyperechogenic on ultrasound and hyperhemic at placental examination (Figure 6).³⁶

VV anastomoses. They are superficial, bidirectional, and present in only one quarter of MC placentas (Figure 4). The clinical significance of VV anastomoses is still inconclusive and controversial. Their presence in MC placenta is associated with a 2-fold increase in the risk of TTTS compared to cases with no VV.²⁴⁻²⁷ A recent study has shown that VV anastomoses are associated with TTTS and their presence is an independent risk factor for its development.³⁷

Angioarchitecture patterns in MCMA twins. MCMA placentas have a higher number of AA, lower number of AV, and a similar number of VV anastomoses than MCDA placentas.^{24,38,39} (Figure 7). This specific vascular pattern could explain the low incidence of TTTS in MCMA twins.³⁹ Large-diameter AA anastomoses are generally present between the 2 umbilical cord circulations in MCMA placentas. This could explain partly the high incidence of discordant congenital anomalies found in MCMA

FIGURE 3

Placental circulation in uncomplicated twin pregnancy



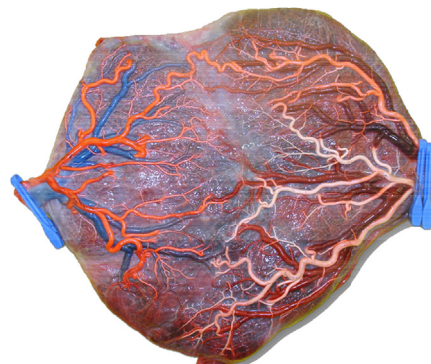

Injection study of placental circulations in uncomplicated monochorionic-diamniotic twin pregnancy at 36 weeks of gestation.

Hubinont. Placental and cord disorders in twin gestations. *Am J Obstet Gynecol* 2015.

twins. Brain and cardiac anomalies may result mainly from transfusion imbalances in the placental circulation during embryogenesis but others defects may be associated with early zygotic abnormal splitting, fusion event, genetic or environmental factors.^{9,24,39}

Discordant growth in twins and placental function

Twin pregnancy is a specific condition in which placental development is physically constrained. Not surprisingly, IUGR is more frequent in twins compared to singletons.^{1,3,40-47} Poor growth affecting both twins may reflect a general uteroplacental dysfunction whereas a discordant twin growth may be attributed to several factors such as genetic growth potential differences between cotwins, placental dysfunction confined to 1 placenta, or unequal share of the placental territory in MC placenta.⁴⁰

Discordant growth between twins is defined by a birthweight difference $>25\%$ between the 2 fetuses. It occurs with a similar incidence of 10-15% in both DC and MC twins.^{24,34} Selective IUGR (sIUGR) is defined by an estimated fetal weight <10 th centile affecting one of the twins. Recent studies have suggested that first-trimester crown-rump length evaluation could

FIGURE 4

Types, characteristics, physiopathological effects, and incidence of vascular anastomoses in monochorionic placentas

Types	Characteristics	Physiopathological Effects	Incidence
Arterio-arterial	Superficial		91% MC placenta
	1. Bidirectional 2. Unidirectional	* Protective for TTTS * Small size associated with TAPS * Increased surviving mortality rate after IUFD * Increased morbidity in discordant growth with abnormal placenta sharing * Big size associated with TRAP	Low number per placenta
Arterio-venous	Deep Unidirectional	* Unbalanced associated with TTTS * Paucity associated with TTTS * Small diameter AV associated with TAPS * Early AV associated with discordant congenital anomalies	95% MC placenta
Veno-venous	Superficial Bidirectional	* Increased surviving mortality rate after IUFD	25% MC placenta

AV, arteriovenous; IUFD, intrauterine fetal death; MC, monochorionic; TAPS, twin anemia polycythemia sequence; TRAP, twin reversed arterial perfusion sequence; TTTS, twin to twin transfusion syndrome.

Hubinont. Placental and cord disorders in twin gestations. Am J Obstet Gynecol 2015.

predict the outcome in twin pregnancies but this is controversial.^{45,46}

The gestational age at diagnosis of the growth discordance is also important for the prognosis. An early IUGR (diagnosed <20 weeks) is associated with either unequal placental sharing or early transfusion unbalances in MC twins and with placental pathologies in DC twins.^{42,43,47} Twins with an early-onset discordant growth have an overall lower survival rate than those

with late-onset discordant and those with concordant growth (83% vs 96% vs 99%; $P < .001$).^{43,47}

Discordant fetal growth in MC twins. In MC twins, IUGR is generally due to unequal placental sharing with a high blood flow transfusion from one twin to the other through large-diameter AV anastomoses.^{23,24,34,41,42} A rescue connecting vessel can protect the smaller twin. If the intertwin transfusion

volume is high in this rescue vessel, the risk of major growth discordance is low.^{24,39-43} In case of early-onset discordant growth, the placentas are more unequally shared, having more and larger AA anastomoses compared with placentas with late-onset discordant or concordant growth.⁴³

The severity of sIUGR can be evaluated according to placental characteristics and blood flow in the umbilical arteries. Type I presents with unequally shared placental mass, average size AA anastomoses, and normal umbilical artery Doppler measurements. Type II is characterized by unequally shared placenta, absent or small AA anastomoses, and continuous increased resistance to blood flow in the umbilical artery (absent or reverse end-diastolic flow). Type III presents with major unequal placental sharing, at least 1 large AA anastomose, and an intermittent increased resistance to blood flow in the umbilical artery.⁴⁰⁻⁴³

It has recently been found that MC twin pregnancies complicated by TTTS and sIUGR are characterized by a decreased angiogenic activity reflecting an abnormal placentation process.⁴⁴

Discordant fetal growth in DC twins. The mechanisms for IUGR in most DC twins are not clearly known. Since twin fetuses share the same maternal environment during gestation, birthweight discordance is related to factors affecting growth of each individual fetus. Several hypotheses have been proposed such as genetic factors and physical interactions at implantation resulting in a less favorable placental insertion in the uterus.⁴⁰ Spiral artery physiological conversion may be restricted in these areas, leading to an impaired vascular perfusion of the placenta later in pregnancy. In one case report of discordant DC twins, the morphological study of the placental-decidual interface showed the development of a rare condition, maternal floor infarcts in the smaller twin placenta responsible for uteroplacental vascular insufficiency.⁴⁸

In most twin studies, there is a correlation between placental and fetal weight. It has been suggested that the

placenta size is more responsible for growth restriction in twins than a placental deficiency.⁴⁹ As the results are not correlated with the growth discordance severity, the data interpretation is limited. Others factors could be involved for explaining growth disturbances in twins. Incomplete conversion of the uteroplacental circulation is associated with chronic ischemia reperfusion of the placental tissue and leads to intermittent perfusion of the intervillous space.^{49,50} The resulting oxygen fluctuation is a potent inducer of oxidative stress and apoptosis in the placenta.^{51,52} Trophoblastic apoptosis is increased in case of preeclampsia and miscarriages and is linked directly with oxidative stress.^{50,51} An excess of placental apoptosis and changes in synthesis of various trophoblastic proteins are found in discordant DC twins confirming the role of oxygenation, apoptosis, and oxidative stress in their growth disturbance.⁵³⁻⁵⁴

Umbilical cord entanglement

This complication is specific of MCMA twinning but has also been described after spontaneous and iatrogenous septostomy in both MCDA and DCDA twins.⁵⁵⁻⁵⁸ Cord entanglement can be detected with ultrasound from 10 gestational weeks using the so-called “Y sign” (Figure 2). Cord entanglement has been associated with a high incidence of intrauterine fetal death.^{5,14,16,59} A regular ultrasound follow-up using 2-dimensional or if available, 3-dimensional and directional color Doppler imaging is recommended (Figure 8).^{17,60} However, a recent systematic review has reported an overall survival rate as high as 88.6% suggesting that ultrasound prenatal diagnosis of cord entanglement did not improve neonatal outcome.⁵⁹ A small cases series has also shown that the presence of a notch in umbilical artery waveform is not associated with an adverse perinatal outcome.⁶¹ Furthermore, even in cases complicated with severe TTTS requiring laser surgery, survival rate remains at 75%,⁶² confirming a better perinatal outcome for MCMA pregnancies than previously reported.

Umbilical proximate cord insertion

Umbilical cord development is essential for an ultimate fetal nutrition. A retrospective study based on 11,980 twins' umbilical cords suggests a combined influence of genetic and environmental factors on their morphological characteristics.⁶³ One of them is the distance between the insertion of the cords in MC twins placenta ranging from 4-25 cm at delivery at term.⁶⁴ A measurement <5th centile (3.3-4 cm) is found in 5% of MC twin pregnancies (Figure 7). It occurs more frequently in MCMA (53%) than in MCDA (3%) placenta. The presence of proximate cord insertion (PCI) in MC placenta is associated with a higher prevalence of AA and VV anastomoses.⁶⁴ A reduced space between the 2 cord insertions is probably not pathogenic but the increased number of VV anastomoses associated with PCI is a well-established factor for adverse fetal outcomes.³⁷ In severe TTTS, the presence of PCI has been associated with higher rates of laser therapy failures due to technical difficulties in accessing the placental equator and preventing all anastomoses from being coagulated

FIGURE 5

Placenta with twin anemio-polycythemia sequence



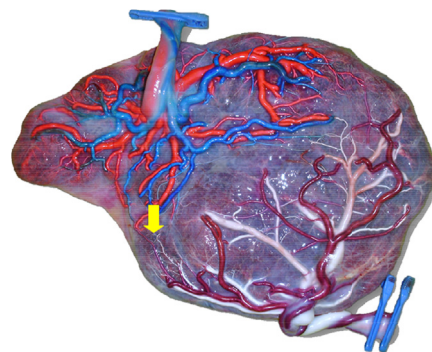

Injection study of monochorionic-diamniotic placenta with spontaneous twin anemia-polycythemia sequence. Note small-diameter arterioarterial anastomose (arrow) at 35 weeks.

Reproduced, with permission, from Lewi et al.²⁴

Hubinont. Placental and cord disorders in twin gestations. *Am J Obstet Gynecol* 2015.

during the procedure.⁶⁴ The data on PCI have been exclusively obtained from morphological placental examination after delivery and there are no data on prenatal sonographic prognostic evaluation of PCI in the management of twins.

FIGURE 6

Placental dichotomy



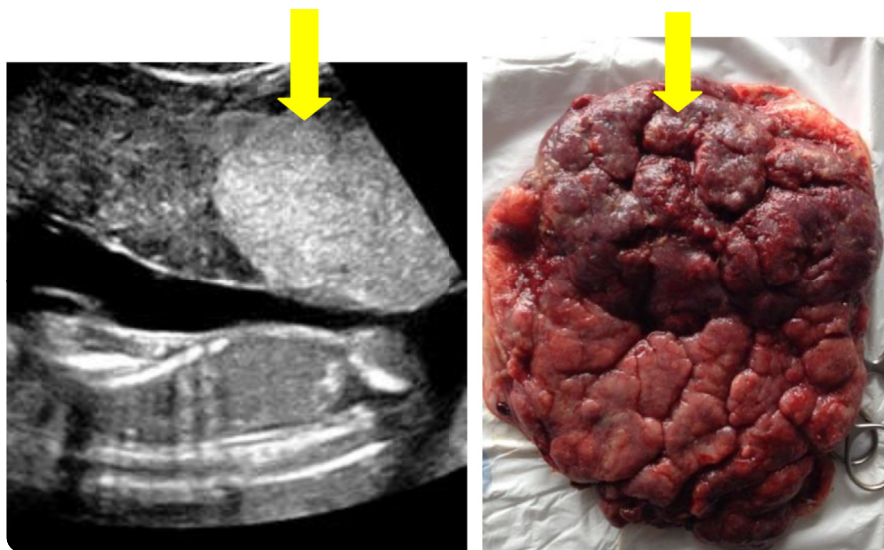

Placental dichotomy associated with spontaneous twin anemia-polycythemia sequence. Ultrasound hyperechogenicity of donor twin placenta (left) and corresponding placental tissue hyperemia (right).

Hubinont. Placental and cord disorders in twin gestations. *Am J Obstet Gynecol* 2015.

FIGURE 7
Proximate umbilical cord insertion



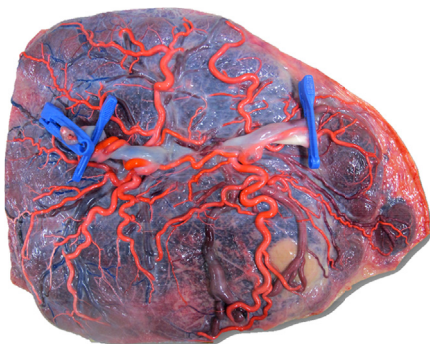

Injection study of monochorionic-monoamniotic placenta with proximate umbilical cord insertion and arterioarterial, venovenous, and arterioarterial anastomoses.

Hubinont. Placental and cord disorders in twin gestations. *Am J Obstet Gynecol* 2015.

Intertwin septum anomalies

A disparity in fluid volume distribution between amniotic sacs creates a fold in the intertwin membranes described as

the “folding sign.”⁶⁵ It is generally associated with a discrepancy in the echogenicity of amniotic fluid. In MCDA twins, the absence of membrane folding at 15-17 weeks is associated with a low incidence (<2%) of TTTS compared to the group with the folding sign subsequently developing TTTS in 43%. This early second-trimester ultrasound sign is a good predictor of twins’ outcome.⁶⁵

Surgical septostomy or accidental rupture of the intertwin membrane during fetoscopic laser photocoagulation for TTTS can increase the risks of complications such as cord entanglement.^{56,66-69} Septostomy can be associated with amniotic membrane flaps and induce a pseudoamniotic band syndrome in 2-3% of the cases involving the limbs or the umbilical cord and leading to amputation and intrauterine death.⁷⁰ Therapeutic septostomy is controversial in TTTS but has been associated with an improvement of fetal and neonatal morbidity, also due to concomitant amniodrainage.^{57,71}

FIGURE 8
Cord entanglement



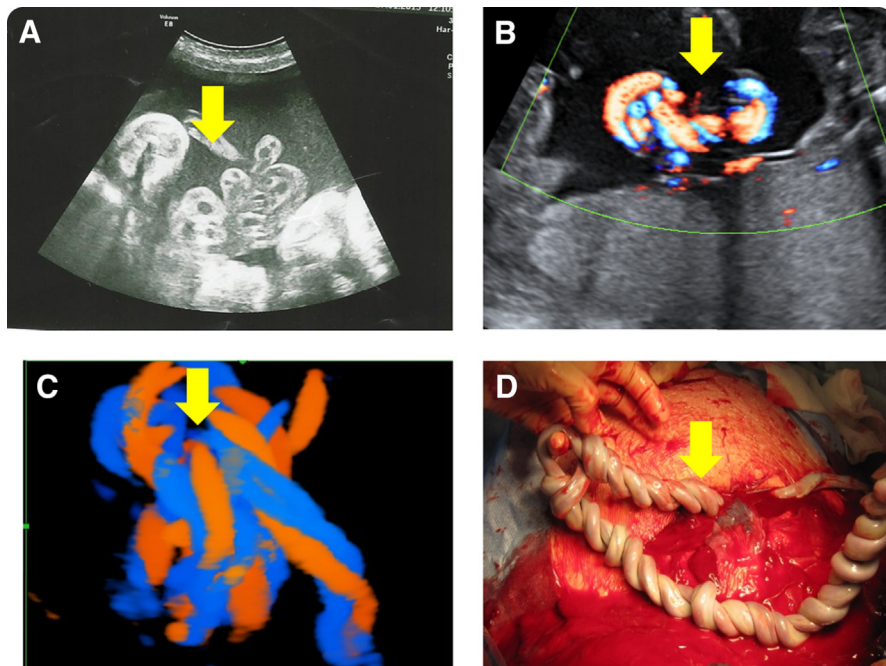

Ultrasound imaging of cord entanglement (arrow) in monochorionic-monoamniotic twins. **A**, Two-dimensional ultrasound at 32 weeks. **B**, Directional color power Doppler at 28 weeks. **C**, Three-dimensional color Doppler inversion mode. **D**, Cord entanglement and twisting at delivery.

Hubinont. Placental and cord disorders in twin gestations. *Am J Obstet Gynecol* 2015.

An intertwin membrane hematoma is a rare complication of DCDA twins generally associated with the development of a subchorionic hematoma under the insertion of the membrane. On ultrasound, it appears as a hypoechoic mass located between the intertwin membranes and should be managed as marginal placental abruption.⁷²

Nonspecific placental and cord anomalies in twins

Complete hydatiform mole in twin gestation

A classic or complete hydatidiform mole (CHM) may coexist with a normal fetus and placenta in cases of molar transformation of 1 ovum in a dizygotic twin pregnancy.^{73,74} This rare complication of twin gestation can be misdiagnosed during the first trimester if the molar tissue partially covers the normal placenta. An accurate detection of the CHM is possible at the end of the first trimester (Figure 9). The differential diagnosis includes mainly large cystic placenta, mesenchymal dysplasia of the placenta, and degenerating uterine fibroids. As pregnancy advances, the marked generalized swelling of the molar tissue with large hemorrhagic areas can be more easily identified and managed accordingly. Twin pregnancies including a CHM are at high risk of developing severe medical complications such as preeclampsia, IUGR, and poor perinatal outcome.⁷⁴

Placental lesions

Systematic reviews have confirmed the essential role of placental pathology, mainly inflammatory and vascular lesions on the neonatal morbidity and mortality in singletons.^{75,76} In twins, these lesions are more frequent as the incidence of complications such as preterm labor, premature rupture of the membranes, preeclampsia, and growth restriction is increased.^{1,5,6} In case of chorioamnionitis, nonspecific placental anomalies such as funisitis, acute and chronic villitis, and deciduitis may be found postnatally.⁷⁷ Placental vascular lesions prevalence is higher in twins than in singletons. Moreover, in MC placenta, histopathology examination

shows a higher incidence of infarctions, subchorial fibrin deposition, and abnormal villous maturation compared to DC twins (41.5% vs 32.9%; $P = .009$).^{78,79} MC twins present also with a higher incidence of fetal vessels thrombosis compared to DC.⁸⁰ Fetal vascular thrombosis is found generally in association with IUGR in MC twins and with hypertensive disorders in DC twins.⁸⁰ The increased incidence of placental infarctions and thrombosis in DC twin placentas compared to MC and singletons may be associated with the higher prevalence of preeclampsia in DC twin pregnancies.⁸¹ These lesions are more likely to be the consequences of abnormal placentation rather than the cause of preeclampsia.

Placenta previa

The overall incidence of placenta previa in twins has been reported to be 40% higher than in singletons after exclusion of confounding factors such as multigravida, advanced gestational age, and smoking.⁸² However, a recent retrospective study has found a similar incidence of placenta previa during the second trimester in singleton and twin pregnancies. In the vast majority of cases in both groups, the low placental location resolved spontaneously during the third trimester.⁸² This controversial study may be explained by the lack of knowledge about chorionicity.

Chorionicity is pivotal in evaluating the risk of placenta previa in twins and an increased risk has been found in DC twins compared with singletons and MC twins.^{82,83} This is probably the consequence of the presence of 2 developing placental masses in DC twins. IVF twins presents with an increased incidence of placenta previa than singleton and spontaneous twins.^{4,83} Determination of placental location is part of routine prenatal ultrasound examination and its diagnostic modality is transvaginal ultrasonography.

Morbidly adherent placenta

The incidence of placenta accreta (PA) has increased 10-fold since the early 1900s and directly correlates with the increasing cesarean delivery rate in most Western

FIGURE 9
Complete hydatiform mole coexisting with fetus



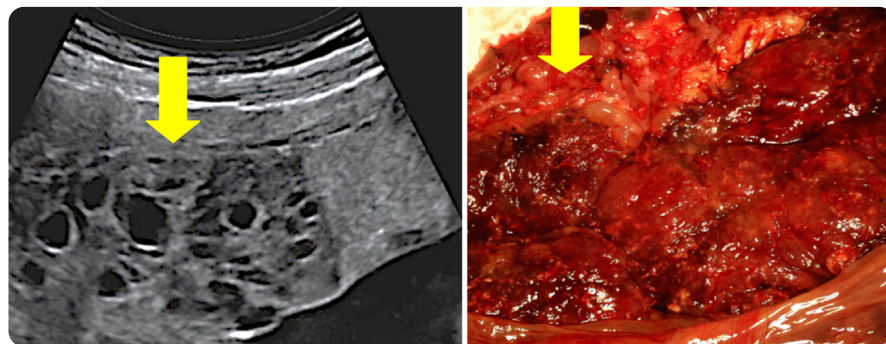

Ultrasound imaging of complete hydatiform mole (left; arrow) coexisting with normal fetus at 11 weeks and macroscopic placental examination showing molar tissue at birth (right; arrow).

Hubinont. Placental and cord disorders in twin gestations. *Am J Obstet Gynecol* 2015.

countries.⁸⁴ There are limited clinical data on the diagnosis and management of PA in twin pregnancies. Three cases of deep PA (percreta) have been reported, all complicated by uterine rupture during the second trimester and requiring an emergency hysterectomy.⁸⁵⁻⁸⁷ Prenatal diagnosis by imaging followed by an adequate management by a multidisciplinary team reduces significantly both morbidity and mortality associated with PA. The specific ultrasound features including the presence of placental lacuna, absence of hypoechogenic line between placenta and myometrium, and transmyometrial bulging of placental sinus at the myometrium and bladder interface should be detected with the same accuracy in twins.⁸⁴

Placental abruption

The risk of developing placental abruption is 2-fold higher in twins compared to singletons.^{88,89} This can be explained by the presence of 2 placentas but also by cofactors such as maternal age, multiparity, premature rupture of the membranes, maternal anemia, and hypertensive-related disorders, which are all increased in twin pregnancies.⁸⁸⁻⁹⁰ More recently, maternal weight has been identified as an additional risk factor for placental abruption with a prepregnancy body mass index <18.5 associated with a higher risk of placental abruption in twin pregnancy compared to normal and obese women.⁹¹ Twin pregnancies complicated by vaginal bleeding in early

pregnancy have an increased risk of abruption.⁹² Finally there is also a theoretical higher risk of abruption of one of the placenta during delivery in the delivery interval between the first and second twin. The development of a hematoma between the placenta and the uterine wall is rarely observed on ultrasound in the second half of pregnancy and the prenatal diagnosis is therefore based on clinical symptoms.

Velamentous cord insertion and vasa previa

A VCI of one of the umbilical cords is 8 times more common in twins than in singletons. MC doubles the risk for VCI

FIGURE 10
Velamentous cord insertion



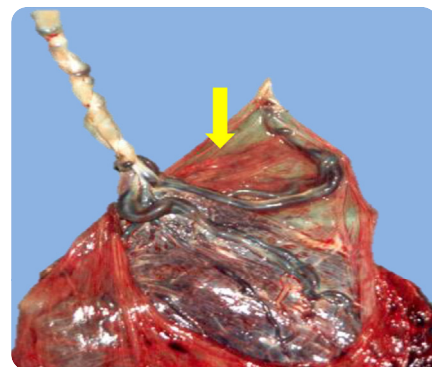

Velamentous cord insertion and vasa previa in monochorionic-diamniotic placenta.

Hubinont. Placental and cord disorders in twin gestations. *Am J Obstet Gynecol* 2015.

TABLE

Recommended morphologic examination of placenta in twins

1. Identification and labeling of cords and placenta(s)
2. Examination of membranes (layers, vasa previa)
3. Number of placenta(s)
4. Macroscopic examination of maternal and fetal placental sides
5. Insertion of umbilical cords (velamentous, proximity)
6. Number of vessels in cords (single umbilical artery)
7. Placental weight and fetal to placental weight ratio
8. In monochorionic twins, identification of vascular anastomoses with or without injection

Hubinont. Placental and cord disorders in twin gestations. *Am J Obstet Gynecol* 2015.

and is associated with a contralateral development of the superficial angio-vasculature suggesting that early angiogenesis is dependent of umbilical cord insertion in relation to the development of the definitive placenta.⁹³⁻⁹⁶ The incidence of VCI, vasa previa, or marginal cord insertion is higher in ART than in spontaneously conceived singletons but similar in both types of twins.^{4,7,97} There is a 3-fold increase in the incidence of VCI in twins presenting with IUGR compared to normally grown twins.⁹⁶ In MC placenta, VCI is associated with a decreased blood flow in the umbilicoplacental circulation with additional risk factor for the vascular thrombosis and development of TTTS.⁹³⁻⁹⁵

Vasa previa is a rare anomaly in both singleton and twin pregnancies but is more common in twins due to the higher incidence of VCI, bilobated placenta, and placenta previa.^{98,99} (Figure 10). Vasa previa in twins has been associated with a higher but unexplained risk of emergency preterm delivery compared to singletons.⁹⁹

Single umbilical artery

In twins, the incidence of single umbilical artery (SUA) is 3 times greater than in singletons (3% vs 1%) but similar in MC and DC twins.¹⁰⁰⁻¹⁰² The fact that MC twins can be discordant for SUA in MC twins indicates that environmental factors play a role for determining the occurrence

of this anomaly.^{9,101} SUA twins are at higher risks of IUGR and preterm delivery <28 weeks. Twin pairs discordant for SUA present with higher growth discordance than those with normal umbilical cords.¹⁰⁰⁻¹⁰³ The sonographic cross-sectional area of the SUA does not appear to show the typical adaptive dilatation usually seen in singleton pregnancies with SUA.¹⁰¹ This apparent failure of umbilical artery compensatory dilatation in twins with SUA could explain partly the increased risk for IUGR in these cases. The prenatal diagnosis of SUA is pivotal for the management of twins presenting with discordant growth.

Postpartum placental examination

The utility of histopathological examination of the placenta and umbilical cord after delivery is directly relevant to many different aspects of perinatology from the epidemiology of specific obstetric complications^{76,104} to malpractice litigation.¹⁰⁵

Morphological examination should start in the delivery room with labelling of placentas and umbilical cords, using different size or shapes of clips (Table). A complete macroscopic report should include placental weight and membranes examination, structure of intertwin membranes, site of insertion and number of vessels in each umbilical cord, and evaluation of vascular anastomoses in MC twins. In DCDA twins, there will be 2 distinct or 1 fused mass of 2 placentas and 2 amniotic sacs separated by a thick membrane. In MCDA twins, there will be a single placental mass and the intertwin membrane appears translucent. In MCMA twins, no intertwin membrane will be seen. A detailed description of the histopathology of the placenta in twins is available from specialized textbooks.^{10,23,106}

Placental and umbilical cord-specific characteristics are found with an increased incidence in twin birthweight discordance.¹⁰⁷ The evaluation of placenta to birthweight ratio or fetal to placental weight ratio (FPR) also provides indirect information on placental development and function during pregnancy. In singleton and twin pregnancies, an abnormal FPR is a good

FIGURE 11

Fetal:placental weight ratio as a function of gestational age in singleton and twin gestations

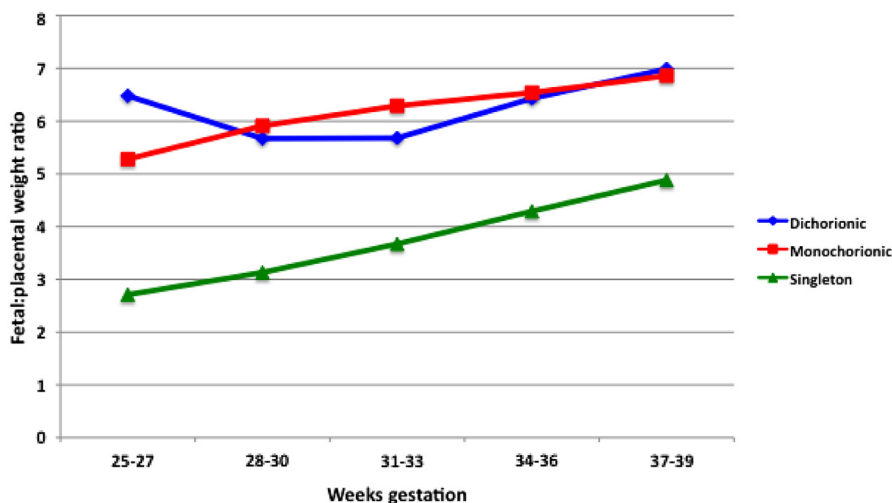

Evolution of fetal to placental weight ratio during gestation in singleton, monochorionic, and dichorionic twin pregnancies.

Adapted from Almog et al.¹¹⁰

Hubinont. Placental and cord disorders in twin gestations. *Am J Obstet Gynecol* 2015.

FIGURE 12

Milk injection of superficial placental anastomoses

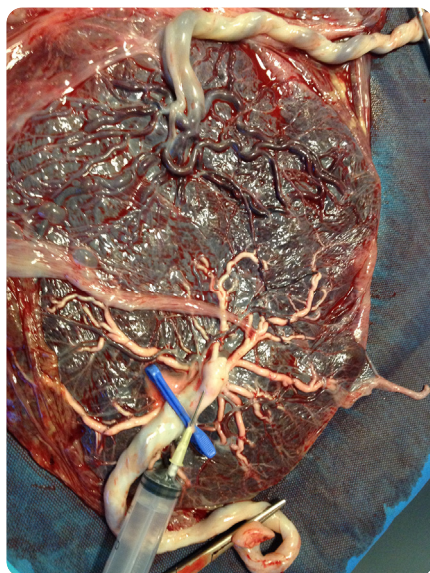

Demonstration of superficial placental anastomoses using milk injection in 1 cord vessel in monochorionic-diamniotic placenta.

Hubinont. Placental and cord disorders in twin gestations. *Am J Obstet Gynecol* 2015.

predictor for short- and long-term adverse outcome during childhood and adulthood such as cardiovascular diseases.^{108,109} Normogram and percentile curves for placental weight and FPR have been established for twin pregnancies.¹¹⁰ An increased FPR reflects a small placental size associated with placental insufficiency.¹¹¹ In twin gestation, both birthweight and the FPR are increased compared to singletons.^{110,112} The FPR increases throughout gestation in singletons but remains stable in twins (Figure 11). During the third trimester, FPR is higher in MC than in DC twins suggesting a higher degree of placental insufficiency in MC.¹¹² Anomalies of the cord insertion are not correlated with FPR in MC or DC twins. The clinical implications of FPR changes in twin pregnancies remain to be evaluated but could be a predictor association for cardiovascular disease later in life.¹¹² Gross placental lesions such as infarction, thrombosis, and fibrin deposition, and cord with SUA are often found in twin pregnancies complicated by IUGR and/or growth discordance.^{78,79,107}

In MC twins complicated by TTTS, anastomoses can only be accurately evaluated by injection studies (Figures 3, 5, and 7) but these techniques require specific equipment and expertise.^{24,106} A simplified method using milk injection in cord vessels after clamping can be helpful to identify superficial vascular anastomoses (Figure 12).

Conclusions

Perinatal data suggest that in human beings, the high rate of complications observed in twin pregnancies is linked to specific pathophysiological changes in the placentation process. MC twins have higher rates of perinatal mortality, growth discrepancies, and IUGR of both fetuses than DC twins. This suggests that these complications could be related to specific placental angioarchitecture of MC twinning. In MC twins, the most frequent causes for growth restriction are intertwin transfusion unbalances and unequal placental sharing. In DC twins, second- and third-trimester IUGR is generally associated with either primary abnormal cord location or uteroplacental vascular insufficiency.

Most placental and cord anomalies can be diagnosed accurately using ultrasound before delivery. Prenatal diagnosis of anomalies such as placental anastomoses, SUA, or vasa previa have a direct impact on the obstetrical management. Placental morphological examination in twins can provide essential information for evaluating perinatal outcome epidemiology. It can contribute toward a better understanding of intrauterine environment in twin pregnancies. Future research correlating antenatal findings and postnatal histopathological assessment from multiple studies into larger data sets will allow delineation of distinctive clinicopathological associations and further understanding of pathophysiology of complex placenta and cord anomalies in twins. ■

REFERENCES

1. Chauhan S, Scardo J, Hayes E, Abuhamad A, Berghella V. Twins: prevalence, problems, and preterm births. *Am J Obstet Gynecol* 2010;203:305-15.

2. Sunderam S, Kissin DM, Crawford SB, Folger SG, Jamieson DJ, Barfield WD; Centers for Disease Control and Prevention (CDC). Assisted reproductive technology surveillance—United States, 2011. *MMWR Surveill Summ* 2014;63:1-28.
3. The ESHRE Capri Workshop Group. Multiple gestation pregnancy. *Hum Reprod* 2000;15:1856-64.
4. Jauniaux E, Ben-Ami I, Maymon R. Do assisted-reproduction twin pregnancies require additional antenatal care? *Reprod Biomed Online* 2013;26:107-19.
5. Steenhaut P, Hubinont C. Perinatal mortality in multiple pregnancy. In: Ezechi OC, Pettersson KO, eds. *Perinatal mortality*. Croatia: In Tech Europe; 2015. Available at: www.intechopen.com. Accessed July 28, 2015.
6. Conde Agudelo A, Romero R. Prediction of preterm birth in twin gestations using biophysical and biochemical tests. *Am J Obstet Gynecol* 2014;211:583-95.
7. Jauniaux ERM. Multiple gestation pregnancy after assisted reproductive technology. In: Jauniaux ERM, Risk RMB, eds. *Pregnancy after assisted reproductive technology*. Cambridge: Cambridge University Press; 2012:82-92.
8. Davies MJ, Moore VM, Willson KJ, et al. Reproductive technologies and the risk of birth defects. *N Engl J Med* 2012;366:1803-13.
9. McNamara HC, Kane SC, Craig JM, Short RV, Umstad MP. A review of the mechanisms and evidence for typical and atypical twinning. *Am J Obstet Gynecol* (in press).
10. Krauss FT, Redline RW, Gersell DJ, Nelson DM, Dicke JM. Multiple pregnancy. In: *Placental pathology*. Atlas of nontumor pathology, Edt. American Registry of Pathology, Washington, DC: 2004:249-82.
11. Scardo JA, Ellings JM, Newman RB. Prospective determination of chorionicity, amniocity and zygosity in twin gestations. *Am J Obstet Gynecol* 1995;173:1376-80.
12. Cirigliano V, Canadas P, Plaja A, et al. Rapid prenatal diagnosis of aneuploidies and zygosity in multiple pregnancies by amniocentesis with single insertion of the needle and quantitative fluorescent PCR. *Prenat Diagn* 2003;23:629-33.
13. Qu JZ, Leung TY, Liao GJ, et al. Non invasive prenatal diagnosis of twin zygosity by maternal plasma DNA analysis. *Clin Chem* 2013;59:427-35.
14. Kristiansen M, Joensen B, Ekelund C, Petersen O, Sandager P; with the Danish Fetal Medicine Study Group. Perinatal outcome after first-trimester risk assessment in monochorionic and dichorionic twin pregnancies: a population-based register study. *BJOG* 2015 <http://dx.doi.org/10.1111/1471-0528.13326> [Epub ahead of print].
15. Constantine S, Wilkinson C. Double trouble: the importance of reporting chorionicity and amniocity in twin pregnancy ultrasound reports. *J Med Imaging Radiat Oncol* 2015;59:66-9.

16. Van Mieghem T, De Heus R, Lewi L, et al. Prenatal management of monoamniotic twin pregnancies. *Obstet Gynecol* 2014;124:498-506.
17. Hubinont C, Santolaya-Forgas J. A systematic approach to first-trimester ultrasound assessment of twins. *Am J Perinatol* 2010;27:595-8.
18. Bora SA, Papageorgiou AT, Bottomley C, Kirk E, Bourne T. Reliability of transvaginal ultrasonography at 7-9 weeks' gestation in the determination of chorionicity and amnionicity in twin pregnancies. *Ultrasound Obstet Gynecol* 2008;32:618-21.
19. Carroll SG, Soothill PW, Abdel-Fattah SA, Porter H, Montague I, Kyle PM. Prediction of chorionicity in twin pregnancies at 10-14 weeks of gestation. *BJOG* 2002;109:182-6.
20. Blumenfeld YJ, Momirova V, Rouse DJ, et al. *Eunice Kennedy Shriver* National Institute of Child Health and Human Development Maternal-Fetal Medicine Units Network. Accuracy of sonographic chorionicity classification in twin gestations. *J Ultrasound Med* 2014;33:2187-92.
21. Shen O, Samueloff A, Beller U, Rabinowitz R. Number of yolk sacs does not predict amnionicity in early first-trimester monochorionic multiple gestations. *Ultrasound Obstet Gynecol* 2006;27:53-6.
22. Murakoshi T, Ishii K, Matsushita M, Shinno T, Naruse H, Torii Y. Monochorionic monoamniotic twin pregnancies with two yolk sacs may not be a rare finding: a report of two cases. *Ultrasound Obstet Gynecol* 2010;36:384-6.
23. Benirschke K, Burton GJ, Baergen RN. Multiples pregnancies. In: *Pathology of the human placenta*, 6th ed. Berlin, Germany: Springer-Verlag Berlin Heidelberg; 2012.
24. Lewi L, Deprest J, Hecher K. The vascular anastomoses in monochorionic twin pregnancies and their clinical consequences. *Am J Obstet Gynecol* 2013;208:19-30.
25. Bajoria R, Wigglesworth J, Fisk NM. Angioarchitecture of monochorionic placentas in relation to the twin-twin transfusion syndrome. *Am J Obstet Gynecol* 1995;172:856-63.
26. Bermúdez C, Becerra CH, Bornick PW, Allen MH, Arroyo J, Quintero RA. Placental types and twin-twin transfusion syndrome. *Am J Obstet Gynecol* 2002;187:489-94.
27. De Paepe ME. Examination of the twin placenta. *Semin Perinatol* 2015;39:27-35.
28. de Villiers SF, Slaghekke F, Middeldorp JM, Walther FJ, Oepkes D, Lopriore E. Arterio-arterial vascular anastomoses in monochorionic placentas with and without twin-twin transfusion syndrome. *Placenta* 2012;33:652-4.
29. Fisk NM, Duncombe GJ, Sullivan MH. The basic and clinical science of twin-twin transfusion syndrome. *Placenta* 2009;30:379-90.
30. de Villiers S, Slaghekke F, Middeldorp JM, et al. Arterio-arterial vascular anastomoses in monochorionic twin placentas with and without twin anemia-polycythemia sequence. *Placenta* 2012;33:227-9.
31. Van Meir H, Slaghekke F, Lopriore E, Van Wijngaarden WJ. Arterio-arterial anastomoses do not prevent the development of twin anemia-polycythemia sequence. *Placenta* 2010;31:163-5.
32. Hecher K, Jauniaux E, Campbell S, Deane C, Nicolaides K. Artery-to-artery anastomosis in monochorionic twins. *Am J Obstet Gynecol* 1994;171:570-2.
33. Denbow ML, Cox P, Talbert D, Fisk NM. Color Doppler energy insonation of placental vasculature in monochorionic twins: absent arterio-arterial anastomoses in association with twin-to-twin transfusion syndrome. *Br J Obstet Gynaecol* 1998;105:760-5.
34. Lewi L, Cannie M, Blickstein I, et al. Placental sharing, birthweight discordance and vascular anastomoses in monochorionic diamniotic twin placentas. *Am J Obstet Gynecol* 2007;197:587.e1-8.
35. Van Winden KR, Quintero RA, Kontopoulos EV, et al. Preoperative twin anemia polycythemia in the setting of twin twin transfusion syndrome (TTTS). *Fetal Diagn Ther* 2015;37:274-80.
36. Stritze A, Thomas S, Somerset D. Placental dichotomy: a hint in twin anemia polycythemia sequence. *J Obstet Gynaecol Can* 2014;36:1097-100.
37. De Villiers SF, Zhao DP, Cohen D, et al. Correlation between veno-venous anastomoses, TTS and perinatal mortality in monochorionic twin pregnancies. *Placenta* 2015;36:603-6.
38. Bajoria R. Abundant vascular anastomoses in monoamniotic versus diamniotic monochorionic placentas. *Am J Obstet Gynecol* 1998;179:788-93.
39. Umur A, van Gemert MJ, Nikkels PG. Monoamniotic-versus diamniotic-monochorionic twin placentas: anastomoses and twin-twin transfusion syndrome. *Am J Obstet Gynecol* 2003;189:1325-9.
40. Lewi L, Devlieger R, De Catte L, Deprest J. Growth discordance. *Best Pract Res Clin Obstet Gynaecol* 2014;28:295-303.
41. Valsky DV, Eixarch E, Martinez JM, Crispi F, Gratacós E. Selective intrauterine growth restriction in monochorionic twins: pathophysiology, diagnostic approach and management dilemmas. *Semin Fetal Neonatal Med* 2010;15:342-8.
42. Gratacós E, Ortiz JU, Martinez JM. A systematic approach to the differential diagnosis and management of the complications of monochorionic twin pregnancies. *Fetal Diagn Ther* 2012;32:145-55.
43. Lewi L, Gucciardo L, Huber A, et al. Clinical outcome and placental characteristics of monochorionic diamniotic twin pairs with early- and late-onset discordant growth. *Am J Obstet Gynecol* 2008;199:511.e1-7.
44. Yinon Y, Ben Meir E, Berezowsky A, et al. Circulating angiogenic factors in monochorionic twin pregnancies complicated by twin-to-twin transfusion syndrome and selective intrauterine growth restriction. *Am J Obstet Gynecol* 2014;210:141.e1-7.
45. Johansen ML, Oldenburg A, Rosthøj S, Cohn Maxild J, Rode L, Tabor A. Crown-rump length discordance in the first trimester: a predictor of adverse outcome in twin pregnancies? *Ultrasound Obstet Gynecol* 2014;43:277-83.
46. D'Antonio F, Khalil A, Dias T, Thilaganathan B; Southwest Thames Obstetric Research Collaborative. Crown-rump length discordance and adverse perinatal outcome in twins: analysis of the Southwest Thames Obstetric Research Collaborative (STORK) multiple pregnancy cohort. *Ultrasound Obstet Gynecol* 2013;41:621-6.
47. D'Antonio F, Khalil A, Thilaganathan B; Southwest Thames Obstetric Research Collaborative (STORK). Second-trimester discordance and adverse perinatal outcome in twins: the STORK multiple pregnancy cohort. *Br J Obstet Gynecol* 2014;121:422-9.
48. Redline RW, Jiang JG, Shah D. Discordancy for maternal floor infarction in dizygotic twin placentas. *Hum Pathol* 2003;34:822-4.
49. Bleker OP, Wolh H, Oosting J. The placental cause of fetal growth retardation in twin gestation. *Acta Genet Med Gemellol (Roma)* 1995;44:103-6.
50. Khong TY, De Wolf F, Robertson WB, Brosens I. Inadequate maternal vascular response to placentation in pregnancies complicated by pre-eclampsia and by small-for-gestational age infants. *Br J Obstet Gynaecol* 1986;93:1049-59.
51. Burton GJ, Jauniaux E. Oxidative stress. *Best Pract Res Clin Obstet Gynaecol* 2011;25:287-99.
52. Burton GJ, Jauniaux E, Charnock-Jones DS. The influence of the intrauterine environment on human placental development. *Int J Dev Biol* 2010;54:303-12.
53. Almog B, Shehata F, Aljabri S, et al. Placental apoptosis in discordant twins. *Placenta* 2002;23:331-6.
54. Matsubara S, Minakami H, Sato I. Placenta of discordant twins: lack of change in histochemically detectable enzyme activities. *Twin Res* 2000;3:123-8.
55. Jeanty C, Newman E, Jeanty P, Rodts-Palenik S. Prenatal diagnosis of spontaneous septostomy in dichorionic diamniotic twins and review of the literature. *J Ultrasound Med* 2010;29:455-63.
56. Bevilacqua E, Aliberti C, D'Ambrosio V, Giancotti A, Perrone G, La Torre R. Spontaneous septostomy in monochorionic diamniotic twins: difficult diagnosis, difficult management. *J Obstet Gynaecol* 2014;34:359.
57. Hubinont C, Bernard P, Magritte JP, Donnez J. Nd:YAG laser and needle disruption of the interfetal septum: a possible therapy in severe twin-to-twin transfusion syndrome. *J Gynecol Surg* 1996;12:183-9.
58. Arabin B, Laurini RN, van Eyck J. Early prenatal diagnosis of cord entanglement in

monoamniotic multiple pregnancies. *Ultrasound Obstet Gynecol* 1999;13:181-6.

59. Kuwata T, Matsubara S, Suzuki M. 3D Color Doppler of monoamniotic twin cord entanglement. *Arch Gynecol Obstet* 2010;281:973-4.

60. Rossi AC, Prefumo F. Impact of cord entanglement on perinatal outcome of monoamniotic twins: a systematic review of the literature. *Ultrasound Obstet Gynecol* 2013;41:131-5.

61. Auriolles-Garibay A, Hernandez-Andrade E, Romero R, et al. Presence of an umbilical artery notch in monochorionic/monoamniotic twins. *Fetal Diagn Ther* 2014;36:305-11.

62. Peeters SH, Devlieger R, Middeldorp JM, et al. Fetal surgery in complicated monoamniotic pregnancies: case series and systematic review of the literature. *Prenat Diagn* 2014;34:586-91.

63. Antoniou EE, Derom C, Thiery E, Fowler T, Southwood TR, Zeegers MP. The influence of genetic and environmental factors on the etiology of the human umbilical cord: the East Flanders prospective twin survey. *Biol Reprod* 2011;85:137-43.

64. Zhao DP, Peeters SH, Middeldorp JM, et al. Monochorionic placentas with proximate umbilical cord insertions: definition, prevalence and angio-architecture. *Placenta* 2015;36:221-5.

65. Sebire NJ, Souka A, Skentou H, Geerts L, Nicolaides KH. Early prediction of severe twin-to-twin transfusion syndrome. *Hum Reprod* 2000;15:2008-10.

66. Feldman DM, Odibo A, Campbell WA, Rodis JF. Iatrogenic monoamniotic twins as a complication of therapeutic amniocentesis. *Obstet Gynecol* 1998;91:815-6.

67. Cook TL, O'Shaughnessy R. Iatrogenic creation of a monoamniotic twin gestation in severe twin-twin transfusion syndrome. *J Ultrasound Med* 1997;16:853-5.

68. Cruz-Martinez R, Van Mieghem T, Lewi L, et al. Incidence and clinical implications of early inadvertent septostomy after laser therapy for twin-twin transfusion syndrome. *Ultrasound Obstet Gynecol* 2011;37:458-62.

69. Peeters SH, Stolk TT, Slaghekke F, et al. Iatrogenic perforation of intertwin membrane after laser surgery for twin-to-twin transfusion syndrome. *Ultrasound Obstet Gynecol* 2014;44:550-6.

70. Ting YH, Lao TT, Law KM, Cheng YK, Lau TK, Leung TY. Pseudoamniotic band syndrome after in utero intervention for twin-to-twin transfusion syndrome: case reports and literature review. *Fetal Diagn Ther* 2015.

71. Hubinont C, Bernard P, Pirot N, Biard J, Donnez J. Twin-to-twin transfusion syndrome: treatment by amniodrainage and septostomy. *Eur J Obstet Gynecol Reprod Biol* 2000;92:141-4.

72. Kacerovsky M, Tosner J. Prenatal diagnosis of an intertwin membrane hematoma. *J Clin Ultrasound* 2010;38:397-9.

73. Jauniaux E, Nicolaides KH. Early ultrasound diagnosis and follow-up of molar pregnancies. *Ultrasound Obstet Gynecol* 1997;9:17-21.

74. Wee L, Jauniaux E. Prenatal diagnosis and management of twin pregnancies complicated by a co-existing molar pregnancy. *Prenat Diagn* 2005;25:772-4.

75. Roescher AM, Timmer A, Erwich JJ, Bos AF. Placental pathology, perinatal death, neonatal outcome, and neurological development: a systematic review. *PLoS One* 2014;9:e89419.

76. Ptacek I, Sebire NJ, Man JA, Brownhill P, Hazell AEP. Systematic review of placental pathology reported in association with stillbirth. *Placenta* 2014;35:552-62.

77. Katzman PJ. Chronic inflammatory lesions of the placenta. *Semin Perinatol* 2015;39:20-6.

78. Kent EM, Breathnach FM, Gillan JE, et al. Placental pathology, birthweight discordance, and growth restriction in twin pregnancy: results of the ESPRiT Study. *Am J Obstet Gynecol* 2012;207:220.e1-5.

79. Eberle AM, Levesque D, Vintzileos AM, Egan JF, Tsapanos V, Salafia CM. Placental pathology in discordant twins. *Am J Obstet Gynecol* 1993;169:931-5.

80. Chan MP, Hecht JL, Kane SE. Incidence and clinicopathologic correlation of fetal vessel thrombosis in mono- and dichorionic twin placentas. *J Perinatol* 2010;30:660-4.

81. Young BC, Wylie BJ. Effects of twin gestation on maternal morbidity. *Semin Perinatol* 2012;36:162-8.

82. Weis MA, Harper LM, Roehl KA, Odibo AO, Cahill AG. Natural history of placenta previa in twins. *Obstet Gynecol* 2012;120:753-8.

83. Romundstad LB, Romundstad PR, Sunde A, von Düring V, Skjaerven R, Vatten LJ. Increased risk of placenta previa in pregnancies following IVF/ICSI: a comparison of ART and non-ART pregnancies in the same mother. *Hum Reprod* 2006;21:2353-8.

84. Jauniaux E, Jurkovic D. Placenta accreta: pathogenesis of a 20th century iatrogenic uterine disease. *Placenta* 2012;33:244-51.

85. Topuz S. Spontaneous uterine rupture at an unusual site due to placenta percreta in a 21-week twin pregnancy with previous cesarean section. *Clin Exp Obstet Gynecol* 2004;31:239-41.

86. Patsouras K, Panagopoulos P, Sioulas V, Salamalekis G, Kassanos D. Uterine rupture at 17 weeks of a twin pregnancy complicated with placenta percreta. *J Obstet Gynaecol* 2010;30:60-1.

87. Nagy PS. Spontaneous rupture of the uterus caused by placenta percreta at 28 weeks of twin pregnancy. *Eur J Obstet Gynecol Reprod Biol* 2003;111:207-9.

88. Ananth CV, Oyelese Y, Yeo L, Pradhan A, Vintzileos AM. Placental abruption in the United States, 1979 through 2001: temporal trends and potential determinants. *Am J Obstet Gynecol* 2005;192:191-8.

89. Ananth CV, Smulian JC, Demissie K, Vintzileos AM, Knuppel RA. Placental abruption among singleton and twin births in the United

States: risk factor profiles. *Am J Epidemiol* 2001;153:771-8.

90. Ananth CV, Smulian JC, Srinivas N, Getahun D, Salihu HM. Risk of infant mortality among twins in relation to placental abruption: contributions of preterm birth and restricted fetal growth. *Twin Res Hum Genet* 2005;8:524-31.

91. Aliyu MH, Alio AP, Lynch O, Mbah A, Salihu HM. Maternal pre-gravid body weight and risk for placental abruption among twin pregnancies. *J Matern Fetal Neonatal Med* 2009;22:745-50.

92. McPherson JA, Odibo AO, Shanks AL, Roehl KA, Macones GA, Cahill AG. Adverse outcomes in twin pregnancies complicated by early vaginal bleeding. *Am J Obstet Gynecol* 2013;208:56.e1-5.

93. Fries MH, Goldstein RB, Kilpatrick SJ, Golbus MS, Callen PW, Filly RA. The role of velamentous cord insertion in the etiology of twin-twin transfusion syndrome. *Obstet Gynecol* 1993;81:569-74.

94. Lopriore E, Sueters M, Middeldorp JM, Oepkes D, Walther FJ, Vandenbussche FP. Velamentous cord insertion and unequal placental territories in monochorionic twins with and without twin-to-twin-transfusion syndrome. *Am J Obstet Gynecol* 2007;196:159.e1-5.

95. Costa-Castro T, De Villiers S, Montenegro N, et al. Velamentous cord insertion in monochorionic twins with or without twin-twin transfusion syndrome: Does it matter? *Placenta* 2013;34:1053-8.

96. De Paepe ME, Shapiro S, Hanley LC, Chu S, Luks FI. Correlation between cord insertion type and superficial choriovascularity in diamniotic-monochorionic twin placentas. *Placenta* 2011;32:901-5.

97. Gavril P, Jauniaux E, Leroy F. Pathologic examination of placentas from singleton and twin pregnancies obtained after in vitro fertilization and embryo transfer. *Pediatr Pathol* 1993;13:453-62.

98. Baulies S, Maiz N, Muñoz A, et al. Prenatal ultrasound diagnosis of vasa previa and analysis of risk factors. *Prenat Diagn* 2007;27:595-9.

99. Bronsteen R, Whitten A, Balasubramanian M, et al. Vasa previa: clinical presentations, outcomes, and implications for management. *Obstet Gynecol* 2013;122:352-7.

100. Heifetz SA. Single umbilical artery: a statistical analysis of 237 autopsy cases and review of the literature. *Perspect Pediatr Pathol* 1984;8:345-78.

101. Klatt J, Kuhn A, Baumann M, Raio L. Single umbilical artery in twin pregnancies. *Ultrasound Obstet Gynecol* 2012;39:505-9.

102. Stout MJ, Odibo AO, Longman R, Shanks AL, Cahill AG. The incidence of isolated single umbilical artery in twins and adverse pregnancy outcomes. *Prenat Diagn* 2013;33:269-72.

103. Byers BD, Saade GR, Harirah HM. Twin pregnancies discordant for single umbilical artery. *J Reprod Med* 2013;58:241-5.

- 104.** Beaudet L, Karuri S, Lau J, Magee F, Lee SK, von Dadelszen P. Placental pathology and clinical outcomes in a cohort of infants admitted to a neonatal intensive care unit. *J Obstet Gynecol Can* 2007;29:315-23.
- 105.** Chang KT. Examination of the placenta: medico-legal implications. *Semin Fetal Neonatal Med* 2014;19:279-84.
- 106.** Fox H, Sebire NJ. Pathology of the placenta, 3rd ed. Philadelphia: Elsevier; 2007.
- 107.** De Paepe ME, Shapiro S, Young L, Luks FI. Placental characteristics of selective birth weight discordance in diamniotic—monochorionic twins gestations. *Placenta* 2010;31:380-6.
- 108.** Salafia CM, Charles AK, Maas EM. Placenta and fetal growth restriction. *Clin Obstet Gynecol* 2006;49:236-56.
- 109.** Risnes KR, Romundstad PR, Nilsen TI, Eskild A, Vatten LJ. Placental weight relative to birth weight and long-term cardiovascular mortality: findings from a cohort of 31,307 men and women. *Am J Epidemiol* 2009;170:622-31.
- 110.** Almog B, Shehata F, Aljabri S, Levin I, Shalom-Paz E, Shrim A. Placenta weight percentile curves for singleton and twins deliveries. *Placenta* 2011;32:58-62.
- 111.** Lao TT, Wong WM. Implications of a high placental ratio in pregnancies with appropriate-for-gestational age neonates. *Gynecol Obstet Invest* 2001;52:34-7.
- 112.** De Paepe ME, Shapiro S, Young LE, Luks FI. Placental weight, birth weight and fetal: placental weight ratio in dichorionic and monochorionic twin gestations in function of gestational age, cord insertion type and placental partition. *Placenta* 2015;36:213-20.