Actinomycosis associated with a permanently implanted duodenal over-the-scope clip



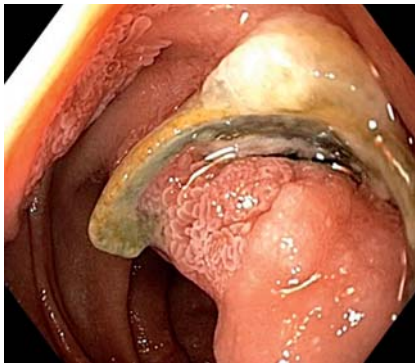

► **Fig. 1** Endoscopic appearance of duodenal actinomycosis associated with an over-the-scope clip that had been in place for 11 years.



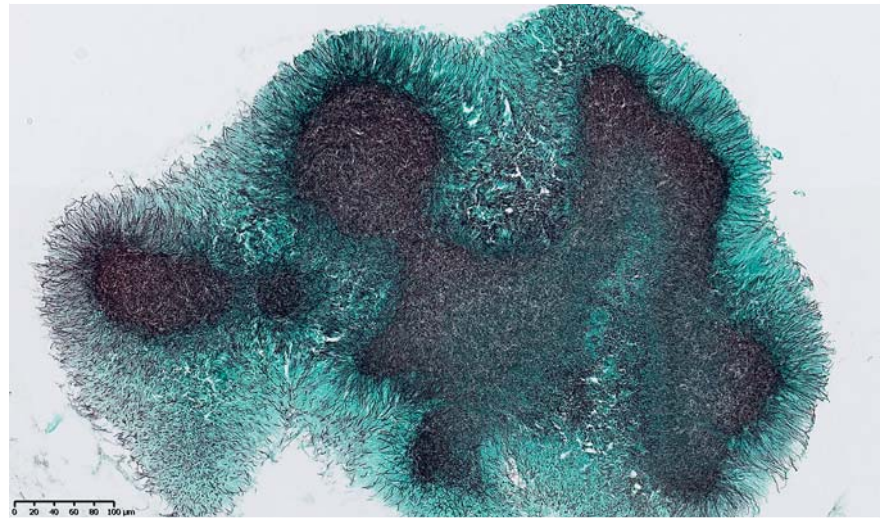

► **Fig. 2** Grocott staining showing the filamentous structures of *Actinomyces*.

The over-the-scope (OTS) clip system is a safe and effective endoscopic therapy for gastrointestinal bleeding, perforation, and leakage [1,2]. A recent review reported an overall complication rate of 1.7% [1]. We report the case of a 76-year-old woman with a complication that arose 11 years after the placement of two OTS clips (Ovesco Endoscopy AG, Tübingen, Germany).

The patient had undergone resection by hybrid endoscopic submucosal dissection of a 25-mm duodenal adenoma 11 years previously. The procedure was technically difficult owing to fibrosis and was ultimately complicated by a micro-perforation, which was managed by the placement of two OTS clips. Histology revealed a tubulovillous adenoma with low grade dysplasia.

Follow-up esophagogastroduodenoscopies showed no signs of recurrence. Biopsy specimens of the scar revealed regenerative mucosa with hyperplastic changes. Both OTS clips stayed in place for 8 years, after which spontaneous dislodgement of one OTS clip occurred. Endoscopic examination then revealed a non-dysplastic mucosal bridge – double lumen appearance of the duodenum – with one clip still correctly placed.



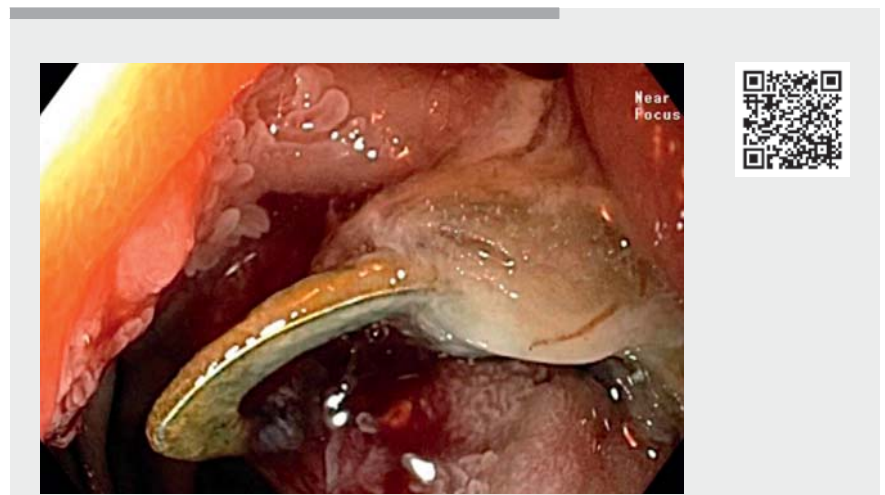

► **Video 1** Diagnosis, treatment and follow-up of actinomycosis associated with a permanently implanted duodenal over-the-scope clip.

Eventually 11 years after placement of the OTS clips, the mucosa surrounding the remaining clip had a villous aspect (► **Fig. 1**); biopsies were taken, which were positive for *Actinomyces* (► **Fig. 2**). A computed tomography scan was performed, which was negative for regional lymphadenopathy and regional spread. Following multidisciplinary discussion, a

penicillin-based treatment was proposed and the OTS clip was successfully extracted. A decision was made not to cut the mucosal bridge, because the patient was asymptomatic. At 6-month follow-up, no signs of recurrence were present (► **Video 1**). Abdominopelvic actinomycosis in immunocompetent people has been described

[3]. In the literature, an association with foreign bodies has been reported, predominantly with intrauterine contraceptive devices [3]. To our knowledge, this is the first published case of actinomyces occurring in relation to an OTS clip.

Endoscopy_UCTN_Code_CPL_1AH_2AC

Competing interests

The authors declare that they have no conflict of interest.

The authors

Carina Leal^{1,2}, **Helene Dano³**, **Leila Belkhir⁴**, **Pierre H. Deprez²**

- 1 Department of Gastroenterology, Centro Hospitalar de Leiria, Leiria, Portugal
- 2 Department of Gastroenterology, Cliniques universitaires Saint-Luc, Université catholique de Louvain, Brussels, Belgium
- 3 Department of Pathology, Cliniques universitaires Saint-Luc, Université catholique de Louvain, Brussels, Belgium
- 4 Department of Internal Medicine and Infectious diseases, Cliniques universitaires Saint-Luc, Université catholique de Louvain, Brussels, Belgium

Corresponding author

Carina Isabel Cordeiro Leal, MD

Department of Gastroenterology, Centro Hospitalar de Leiria, Rua das Olhalvas, Leiria, 2410-197, Portugal
carina.leal@chleiria.min-saude.pt

References

- [1] Kobara H, Mori H, Nishiyama N et al. Over-the-scope clip system: A review of 1517 cases over 9 years. *J Gastroenterol Hepatol* 2019; 34: 22–30
- [2] Tashima T, Ohata K, Sakai E et al. Efficacy of an over-the-scope clip for preventing adverse events after duodenal endoscopic submucosal dissection: a prospective interventional study. *Endoscopy* 2018; 50: 487–496
- [3] Wong VK, Turmezei TD, Weston VC. Actinomyces. *BMJ* 2011; 343: d6099

Bibliography

Endoscopy

DOI 10.1055/a-1540-6468

ISSN 0013-726X

published online 2021

© 2021. Thieme. All rights reserved.

Georg Thieme Verlag KG, Rüdigerstraße 14, 70469 Stuttgart, Germany

ENDOSCOPY E-VIDEOS

<https://eref.thieme.de/e-videos>



Endoscopy E-Videos is a free access online section, reporting on interesting cases and new

techniques in gastroenterological endoscopy. All papers include a high quality video and all contributions are freely accessible online.

This section has its own submission website at

<https://mc.manuscriptcentral.com/e-videos>