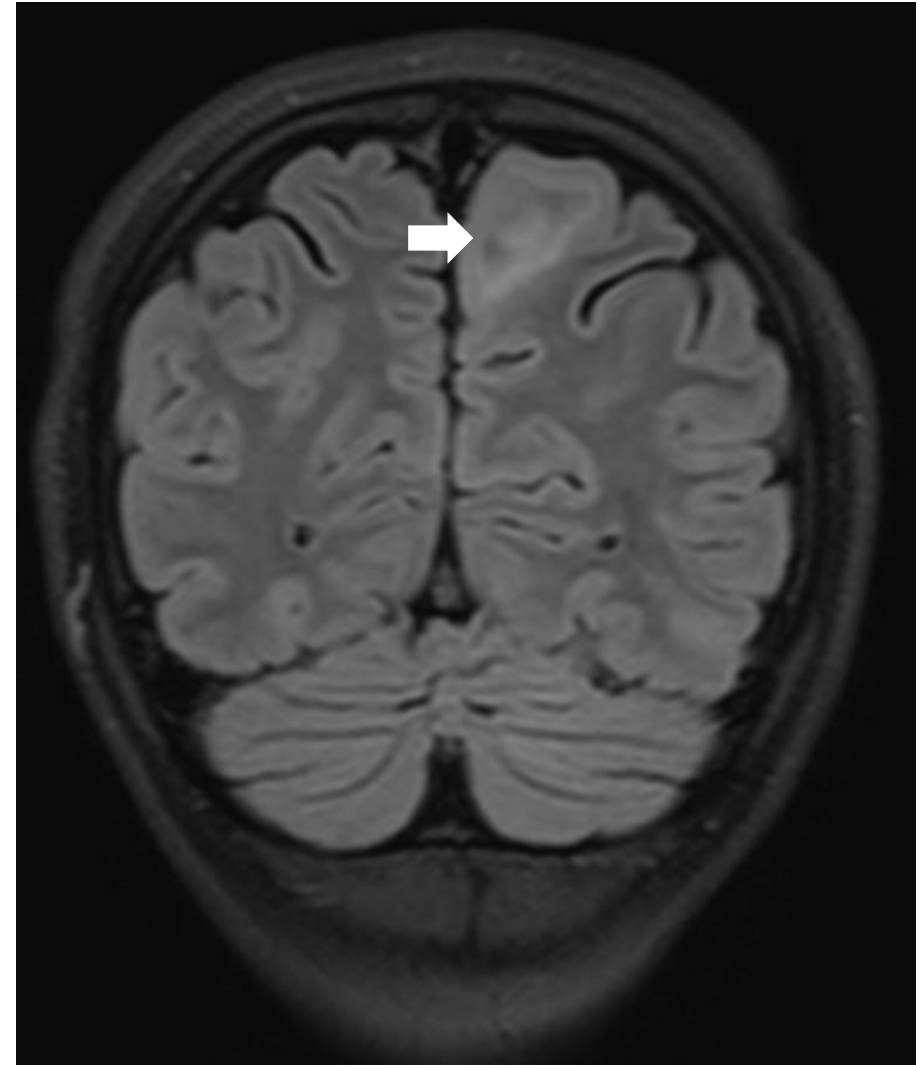
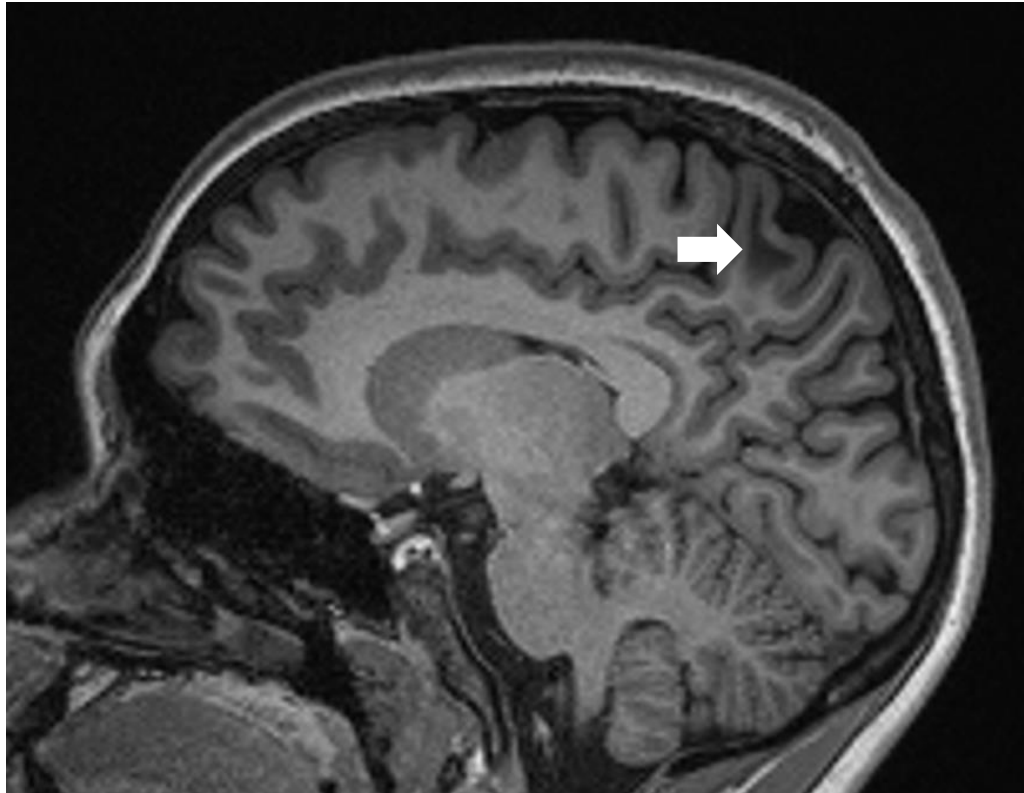




Supplementary Figure S1: Brain MRI sagittal T1 and coronal FLAIR-weighted images demonstrate a left superior parietal subcortical tuber (arrow)